

イメージインタープリテーション

出題2 がん研有明病院

- ・ 症例：29歳 男性

- ・ 主訴：背部腫脹

- ・ 現病歴：X年Y月 背部腫脹を自覚。

前医で針生検・切開生検後に患者希望で当院受診。

- ・ 既往歴、検査所見：特記事項なし。

画像



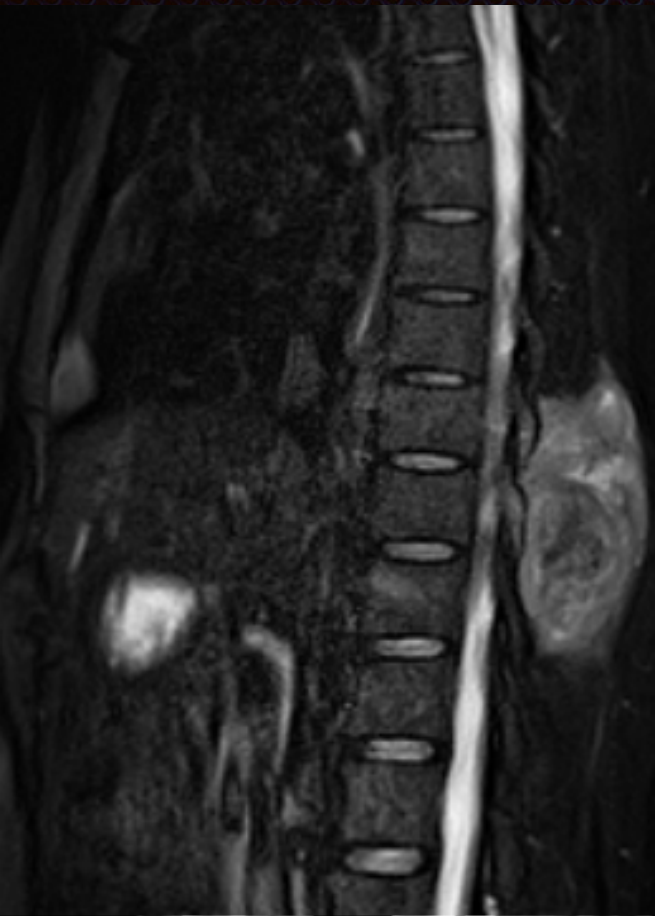

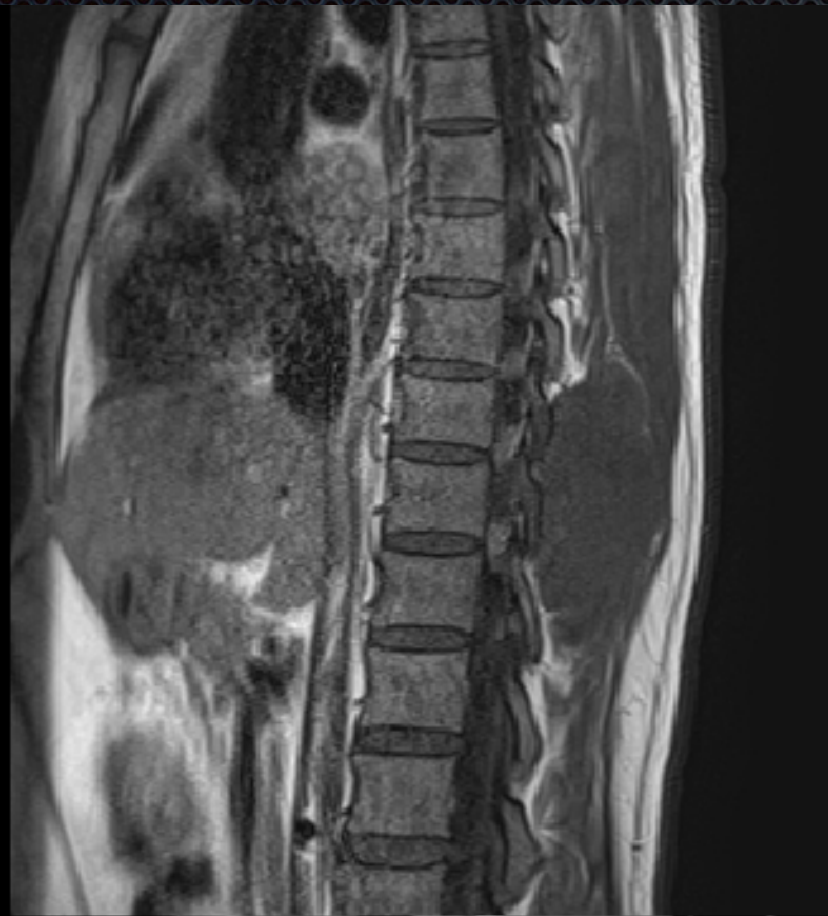

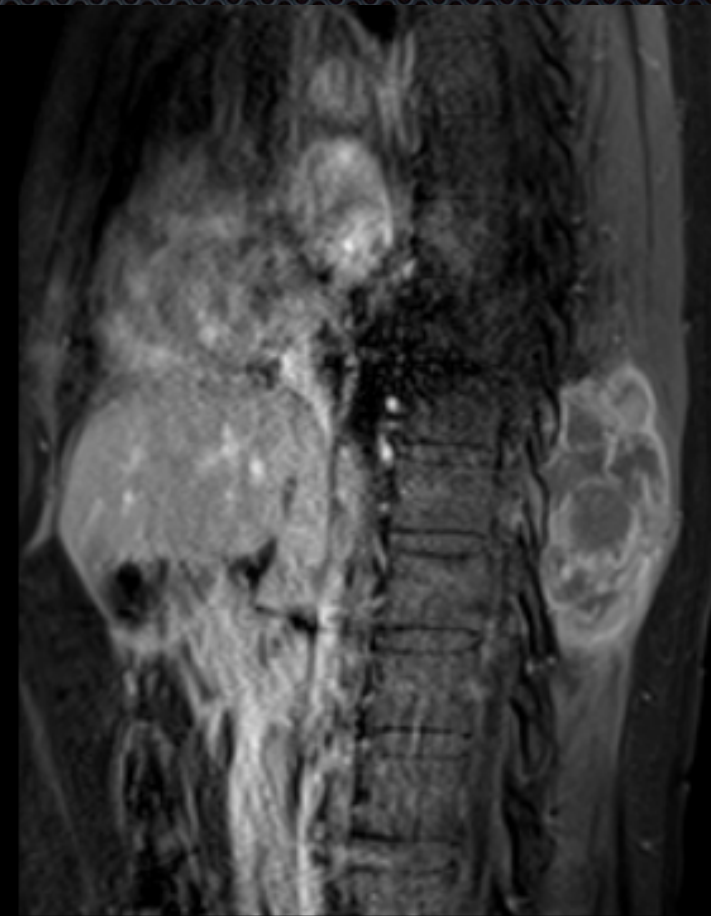

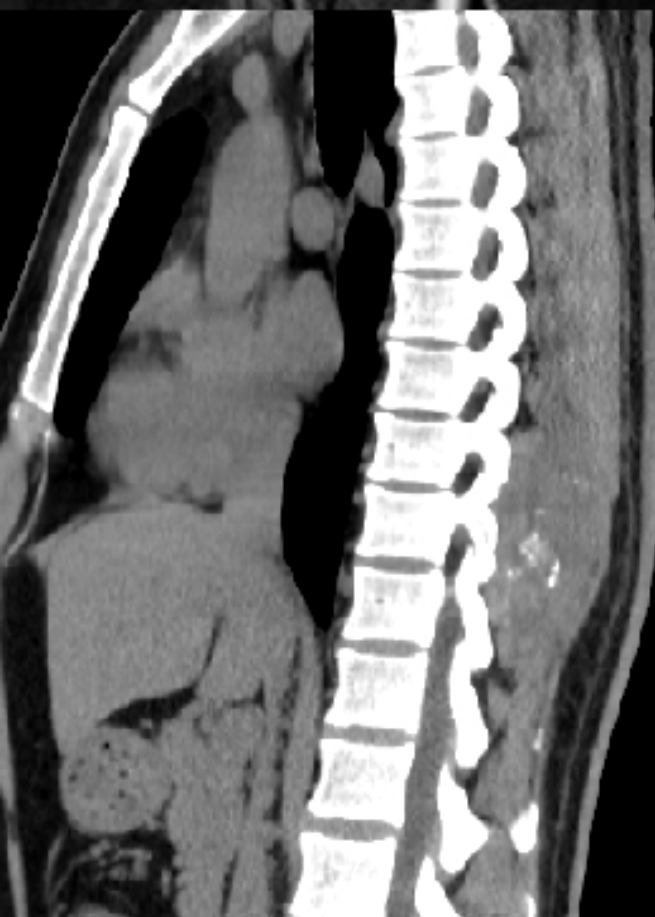

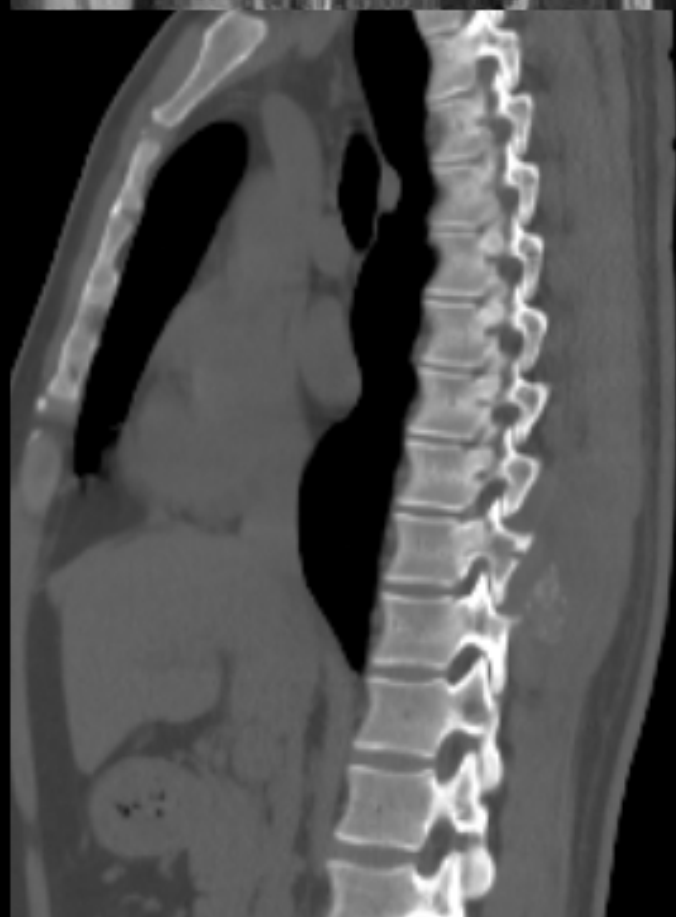

STIR	T1WI	T1WI (造影)
CT (軟部条件)	CT (骨条件)	

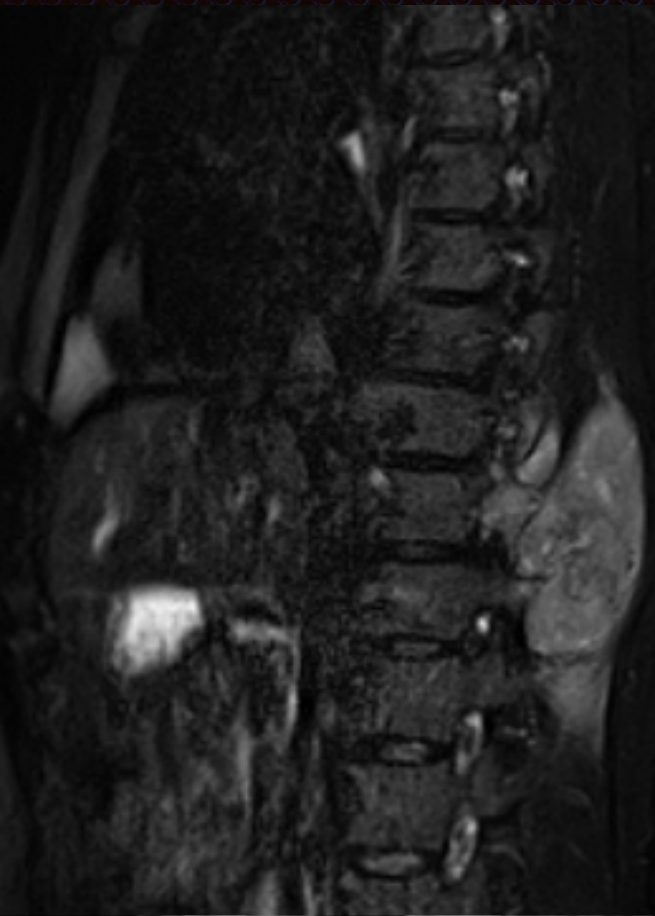

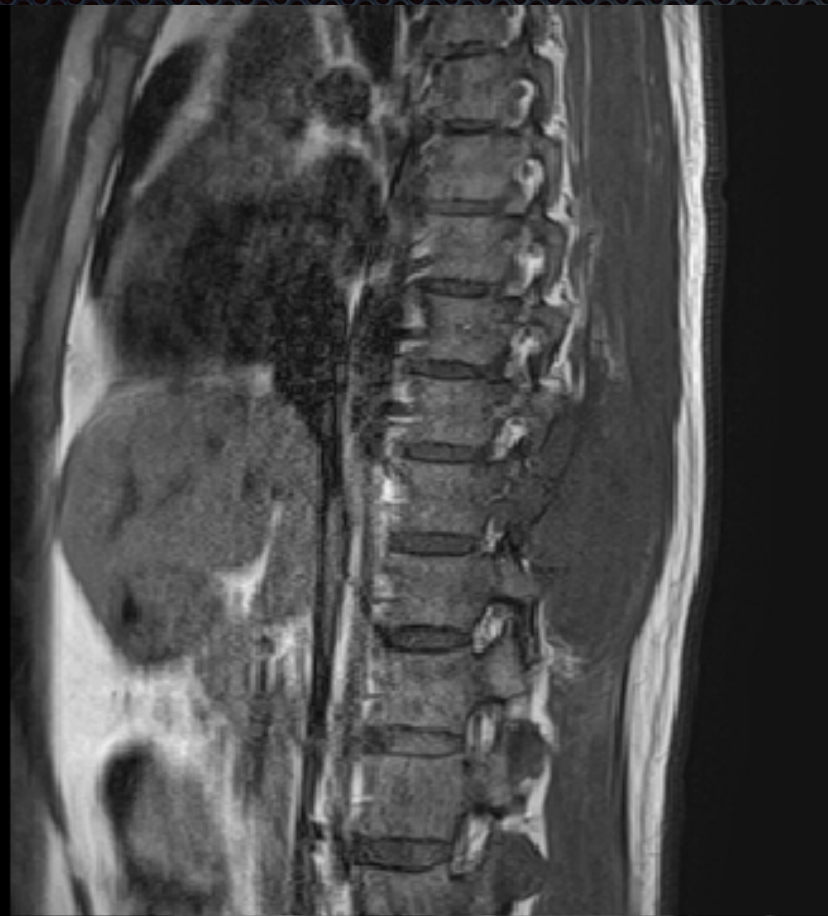

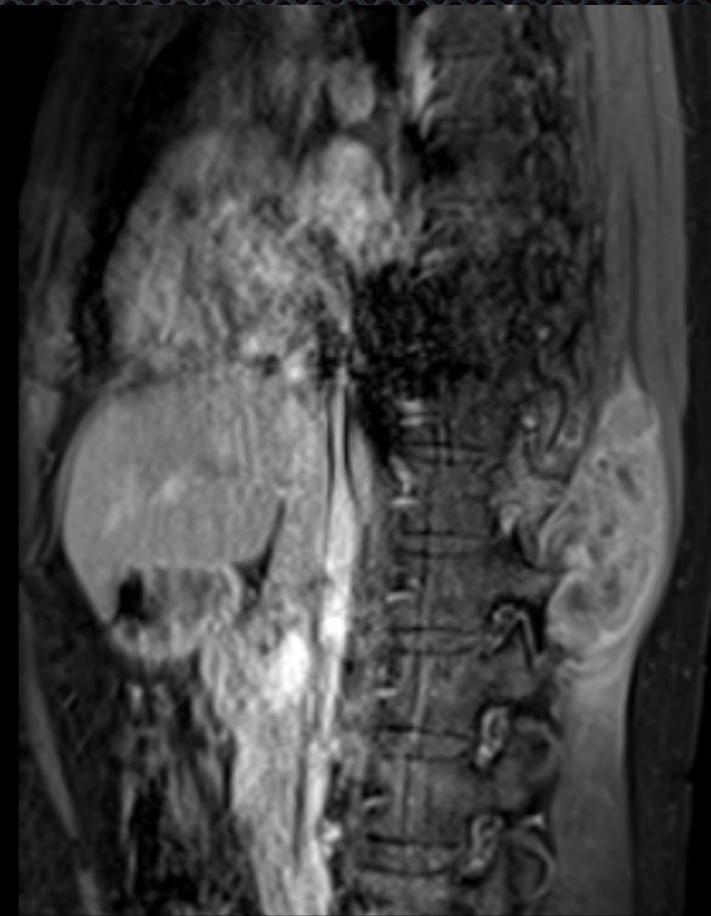

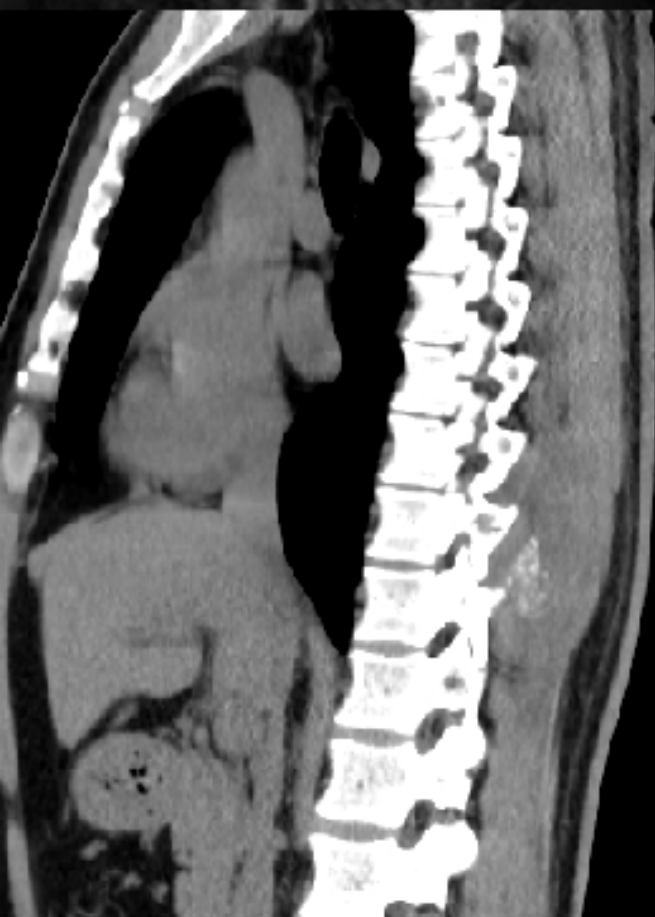

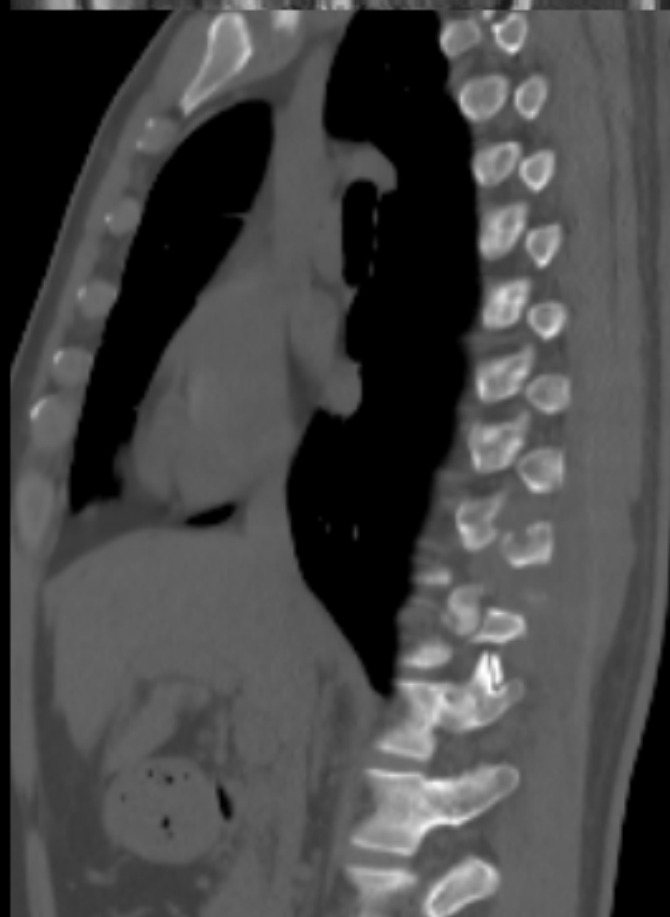

STIR	T1WI	T1WI (造影)
CT (軟部条件)	CT (骨条件)	



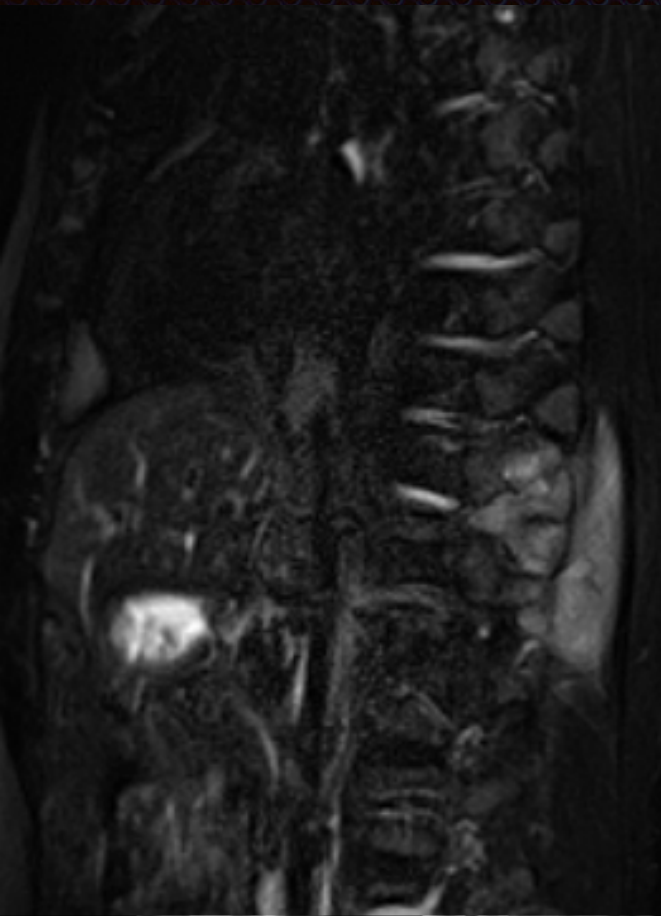

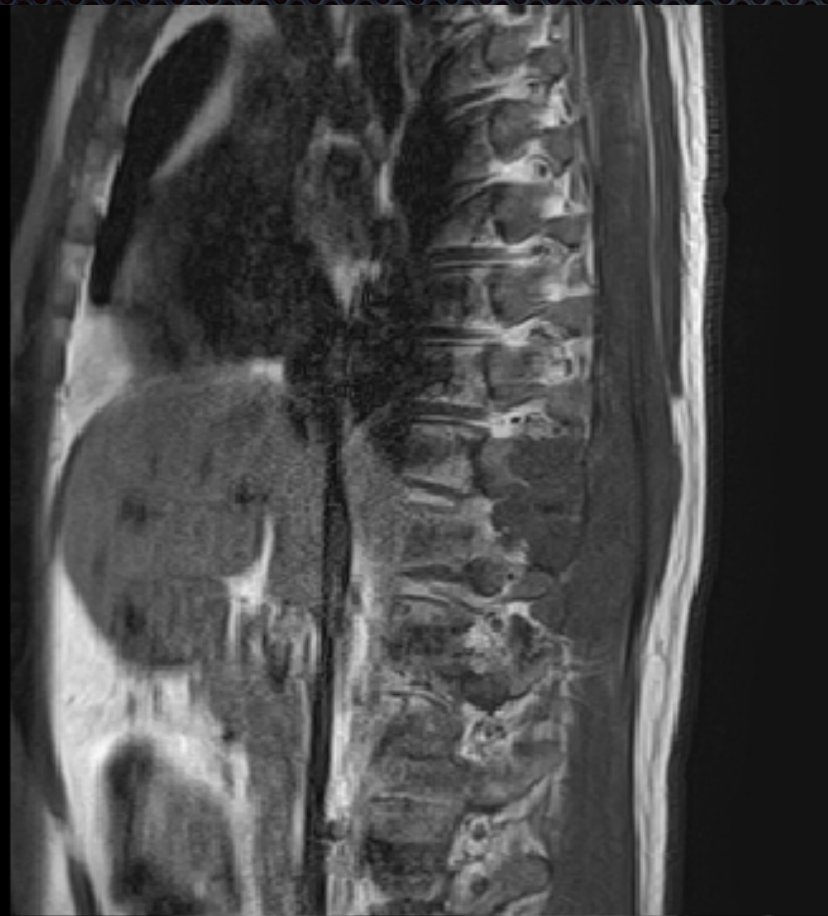

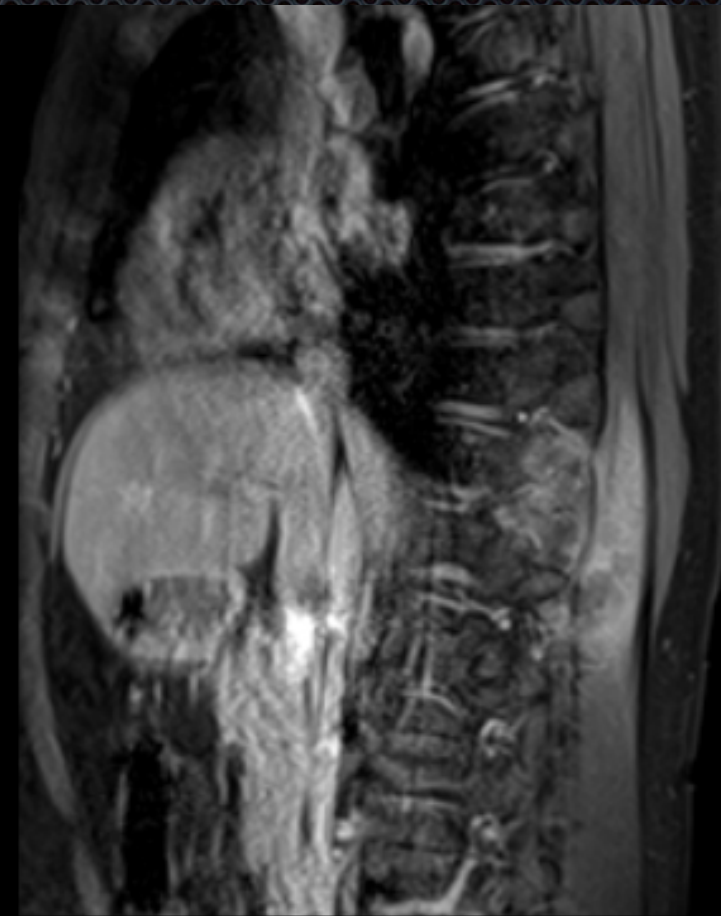

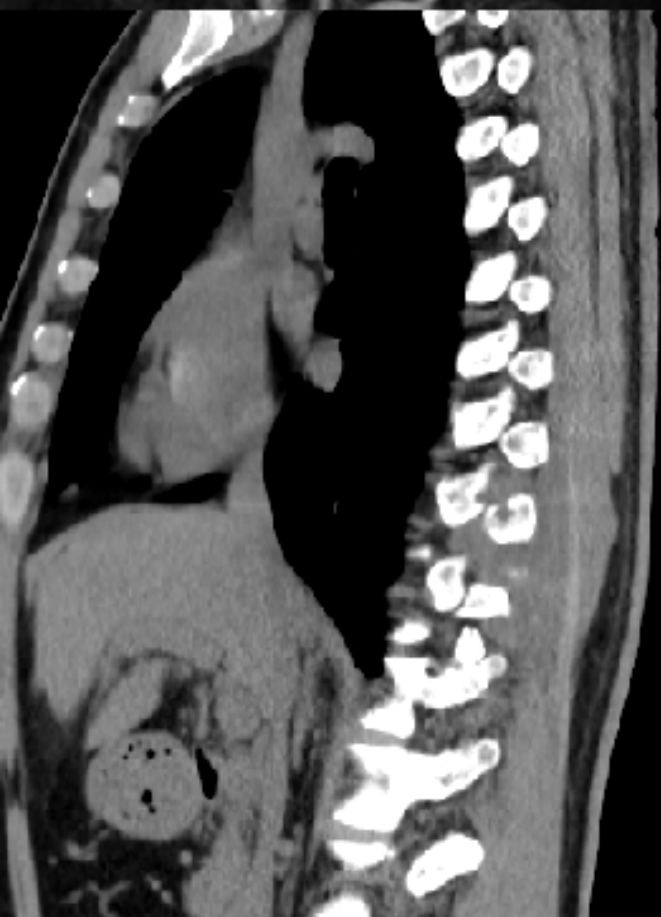

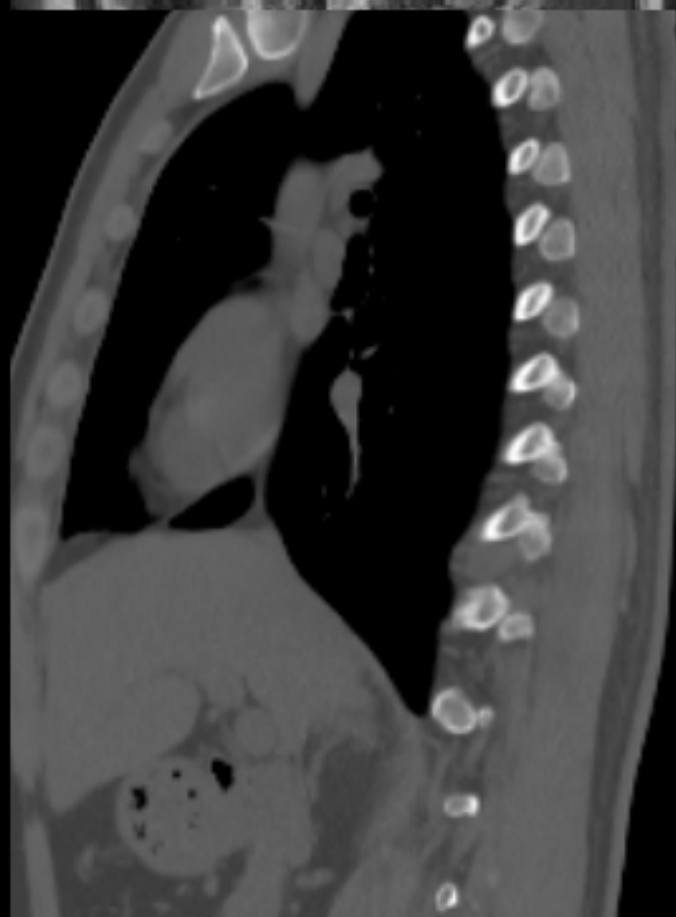

STIR	T1WI	T1WI (造影)
CT (軟部条件)	CT (骨条件)	

T1WI (造影)





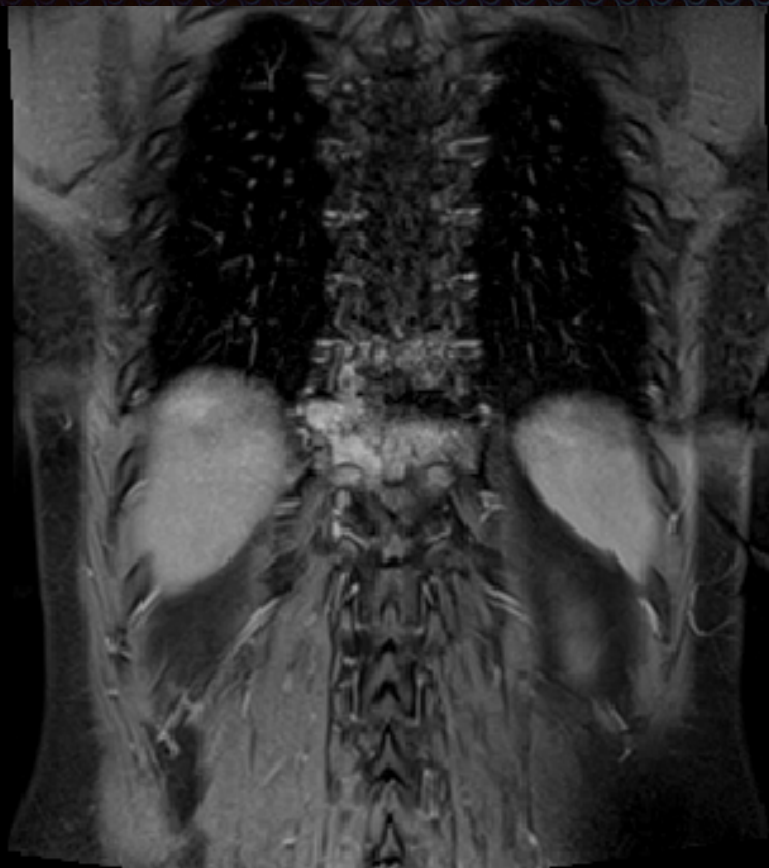

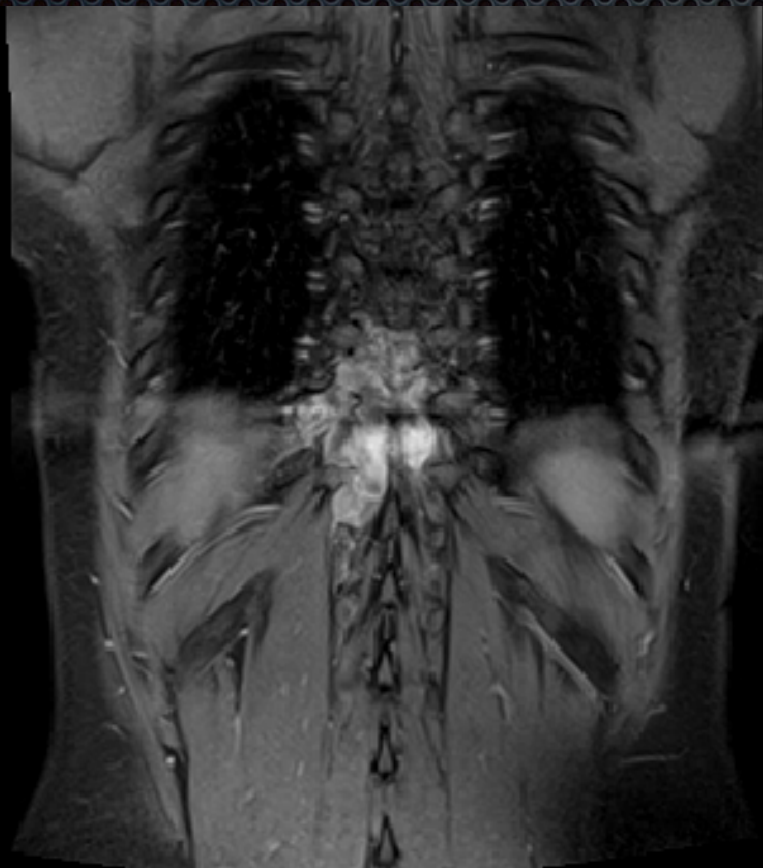

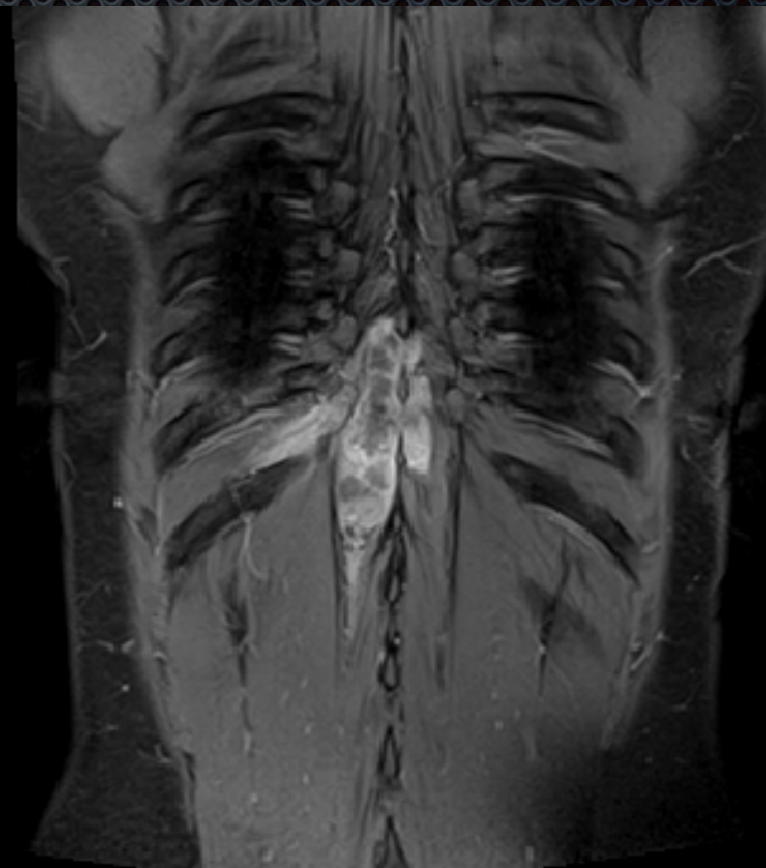

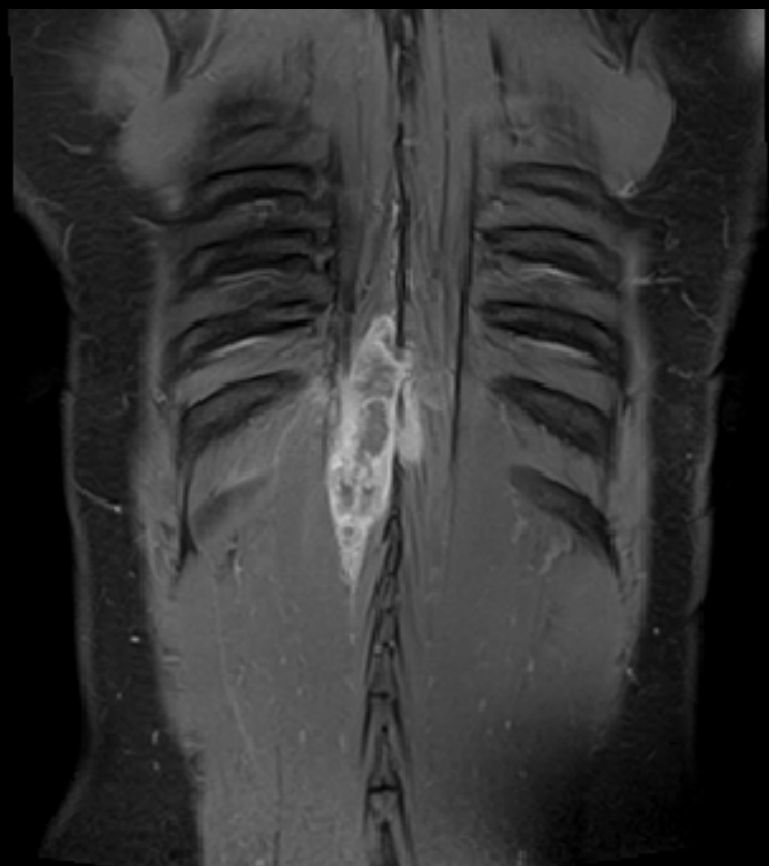

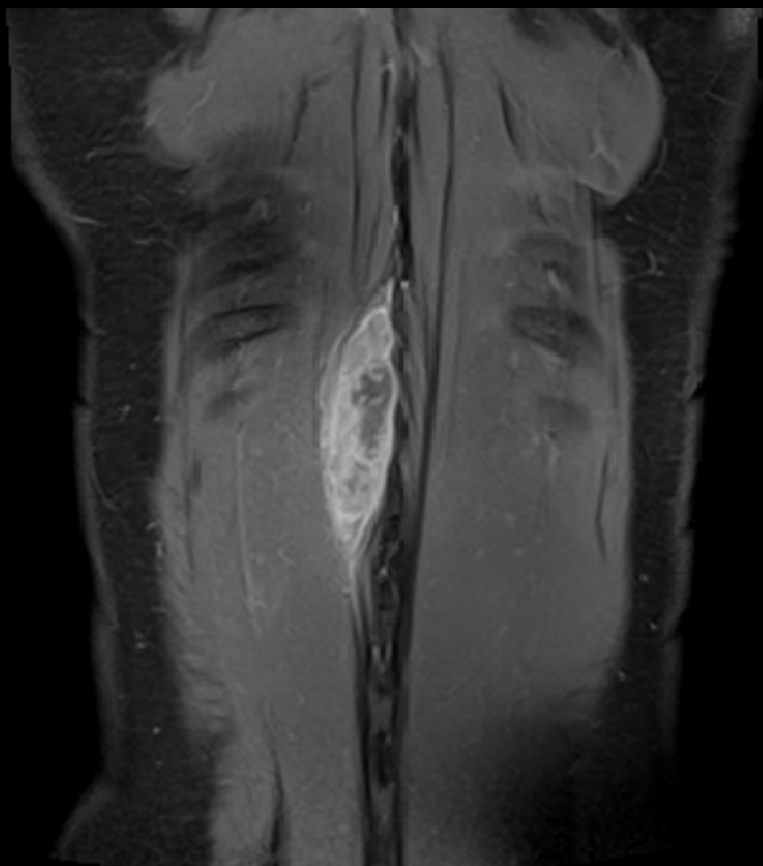

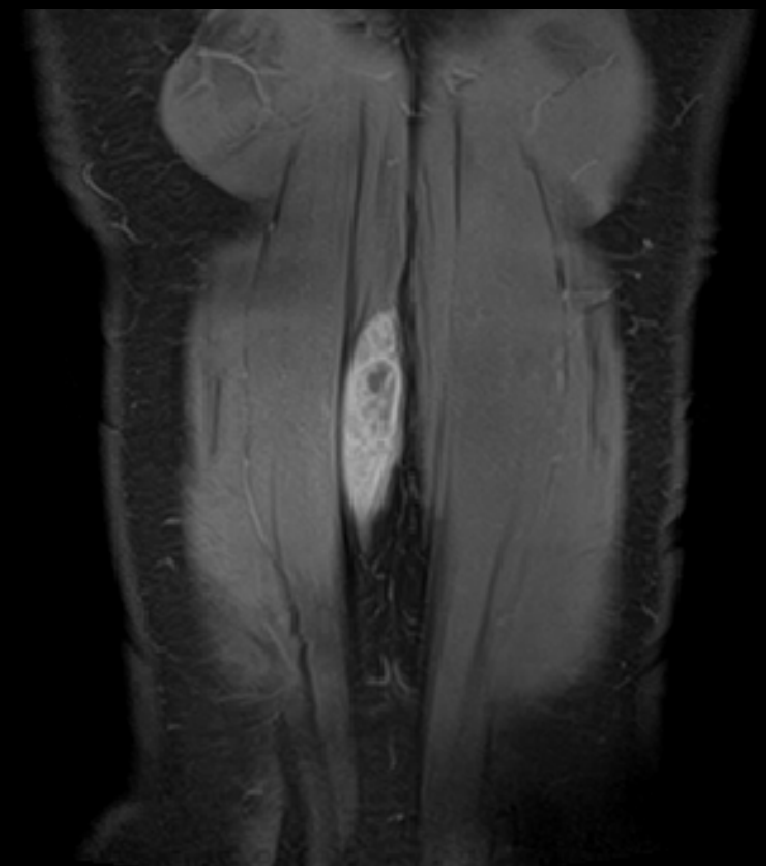

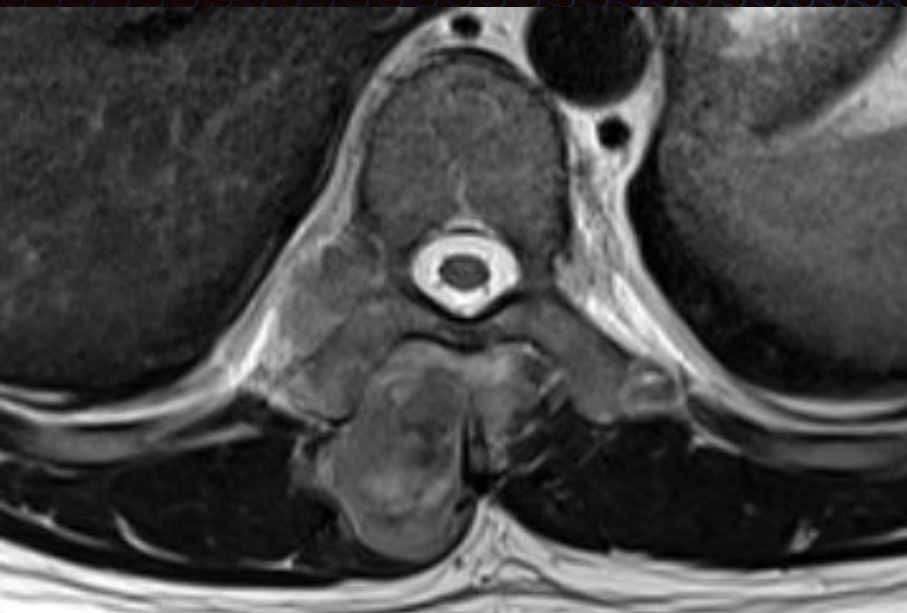

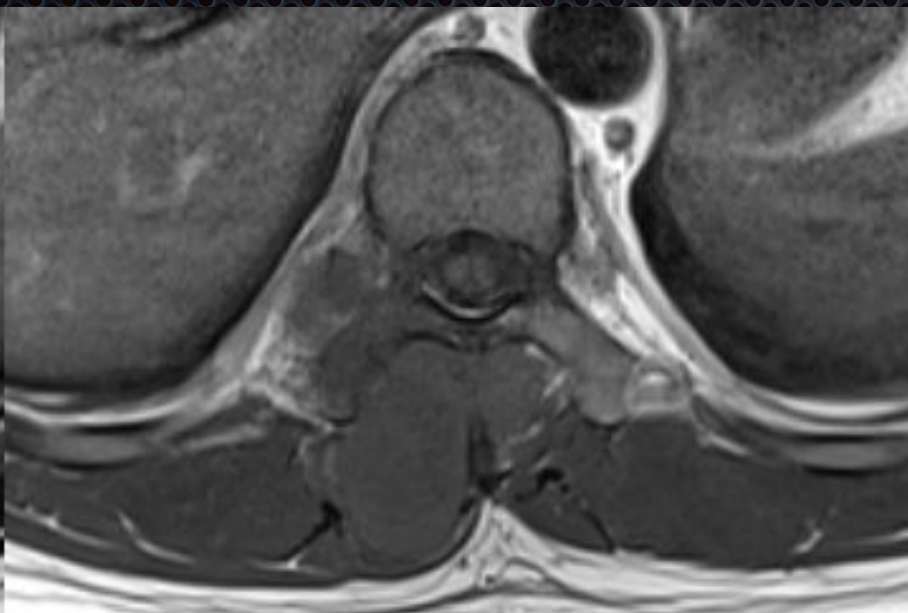

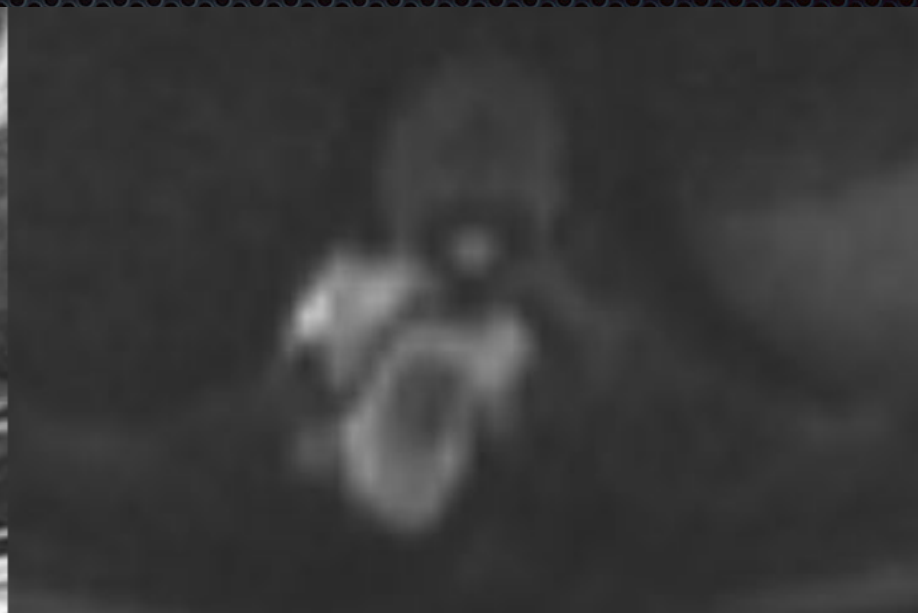

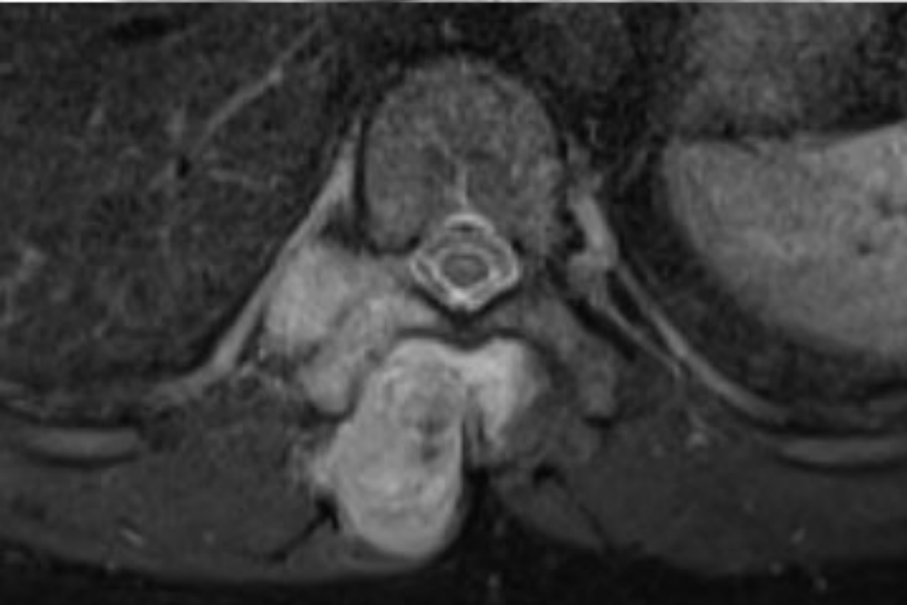

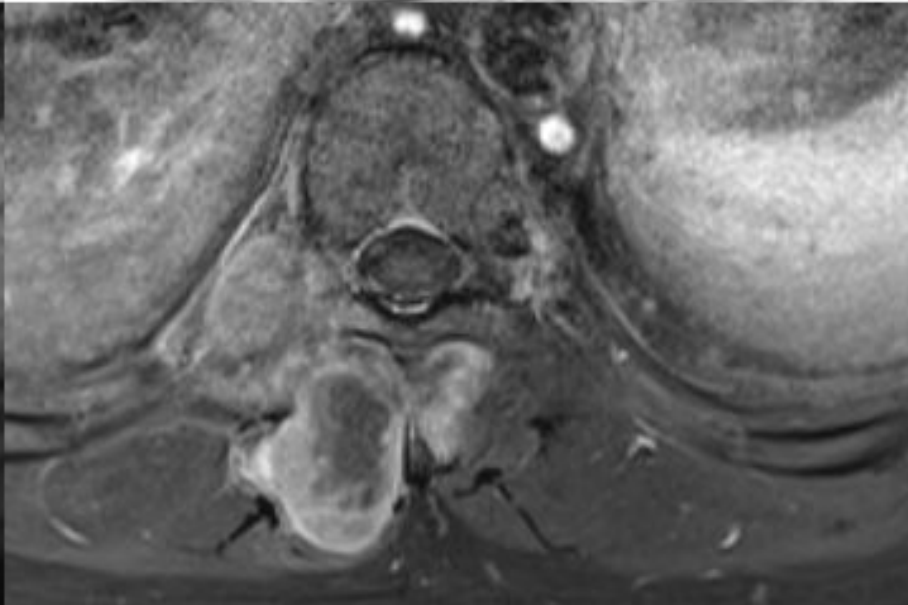

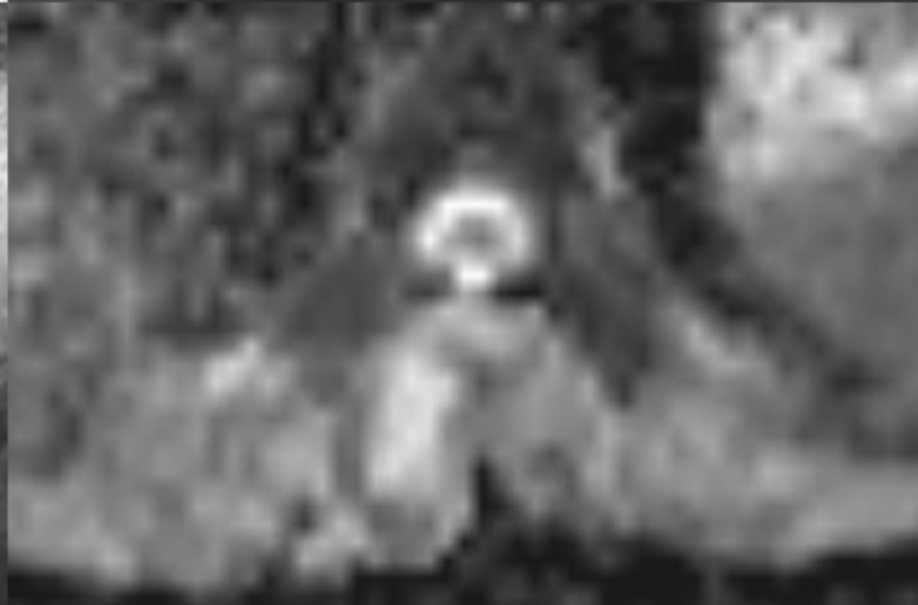

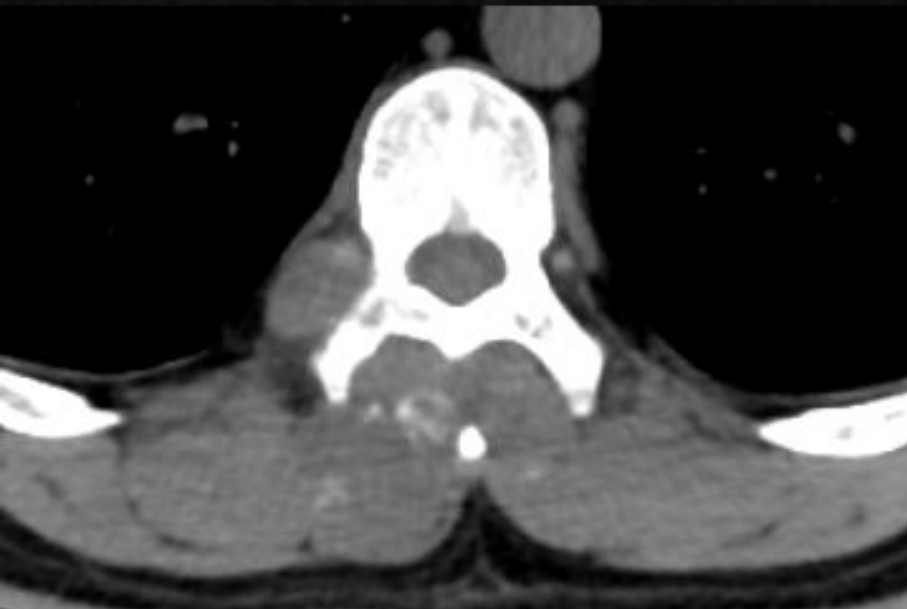

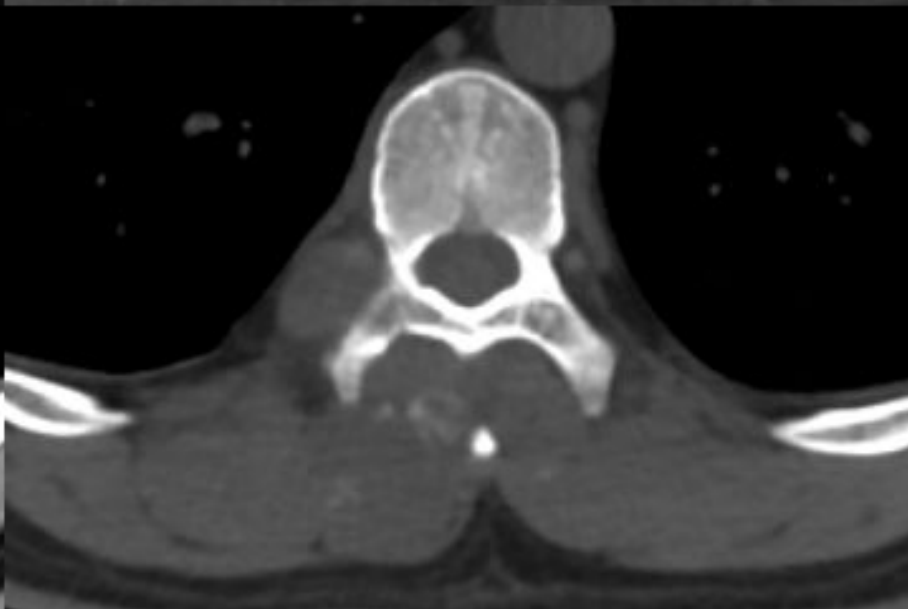

T2WI	T1WI	DWI
STIR	造影 T1WI	ADC map
CT (軟部条件)	CT (骨条件)	



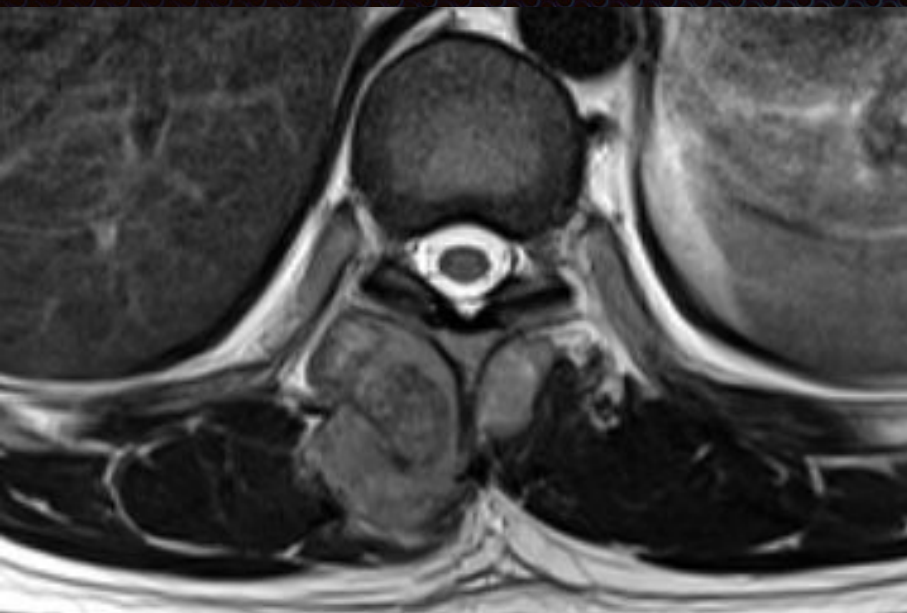

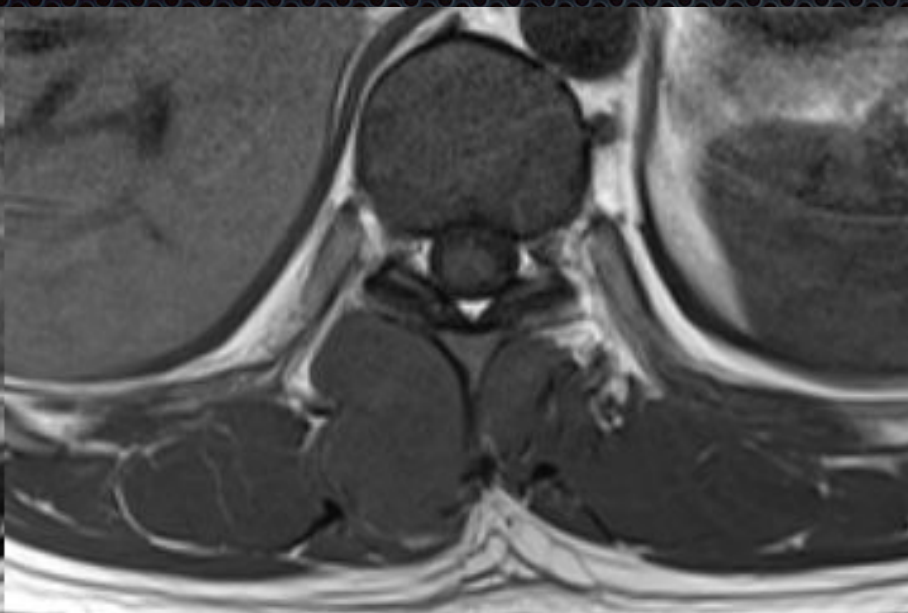

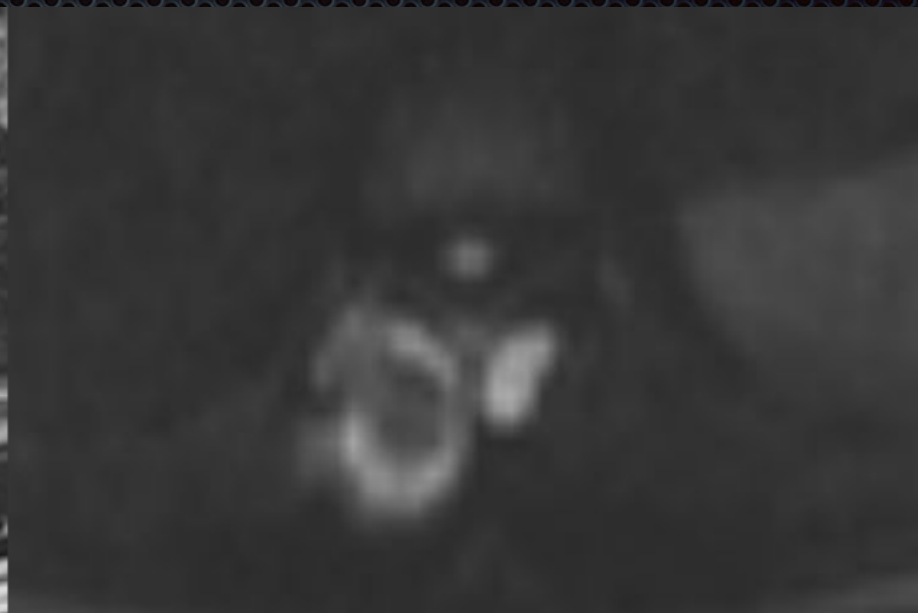

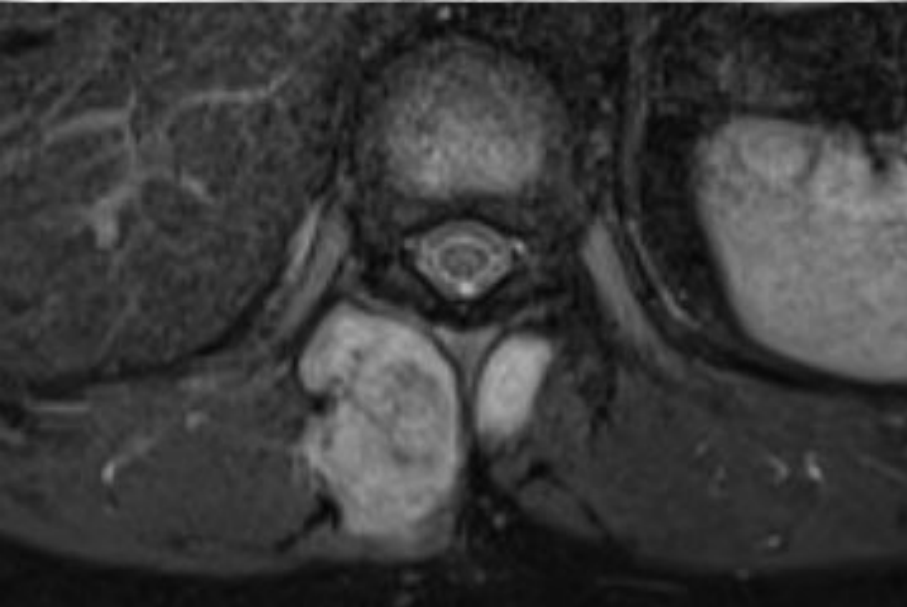

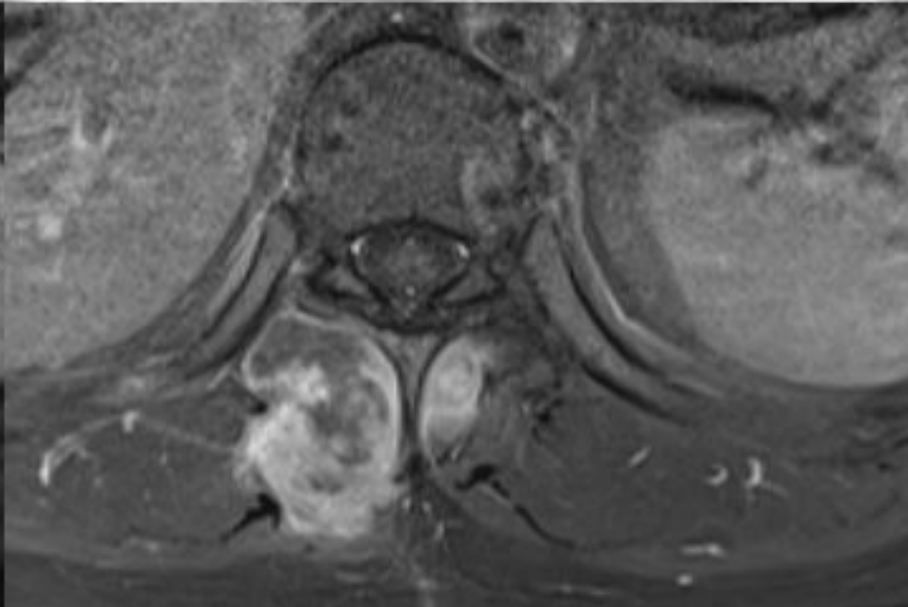

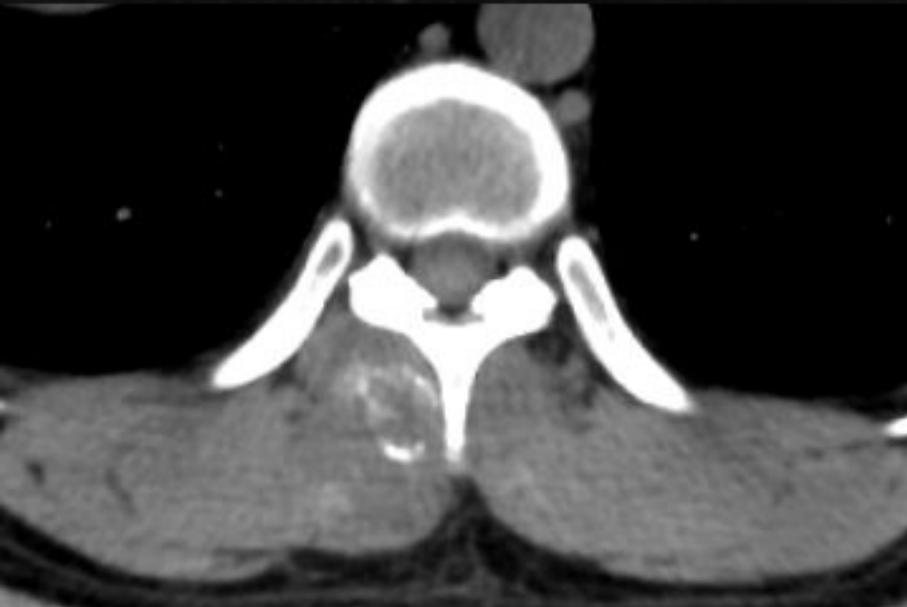

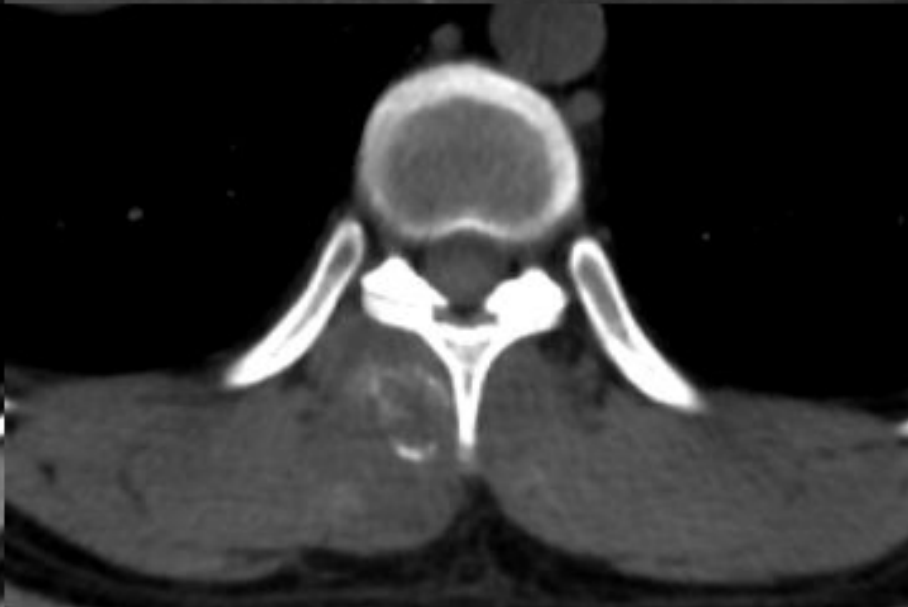

T2WI	T1WI	DWI
STIR	造影 T1WI	ADC map
CT (軟部条件)	CT (骨条件)	