

第32回骨軟部放射線研究会

症例検討

症例5



症例5：39歳 女性

- ・主訴：右下肢の違和感・疼痛
- ・病歴：1ヶ月ほど前より右足関節痛、右足背部の疼痛持続
- ・身体所見：両足関節腫脹あり、鼻部に発赤あり



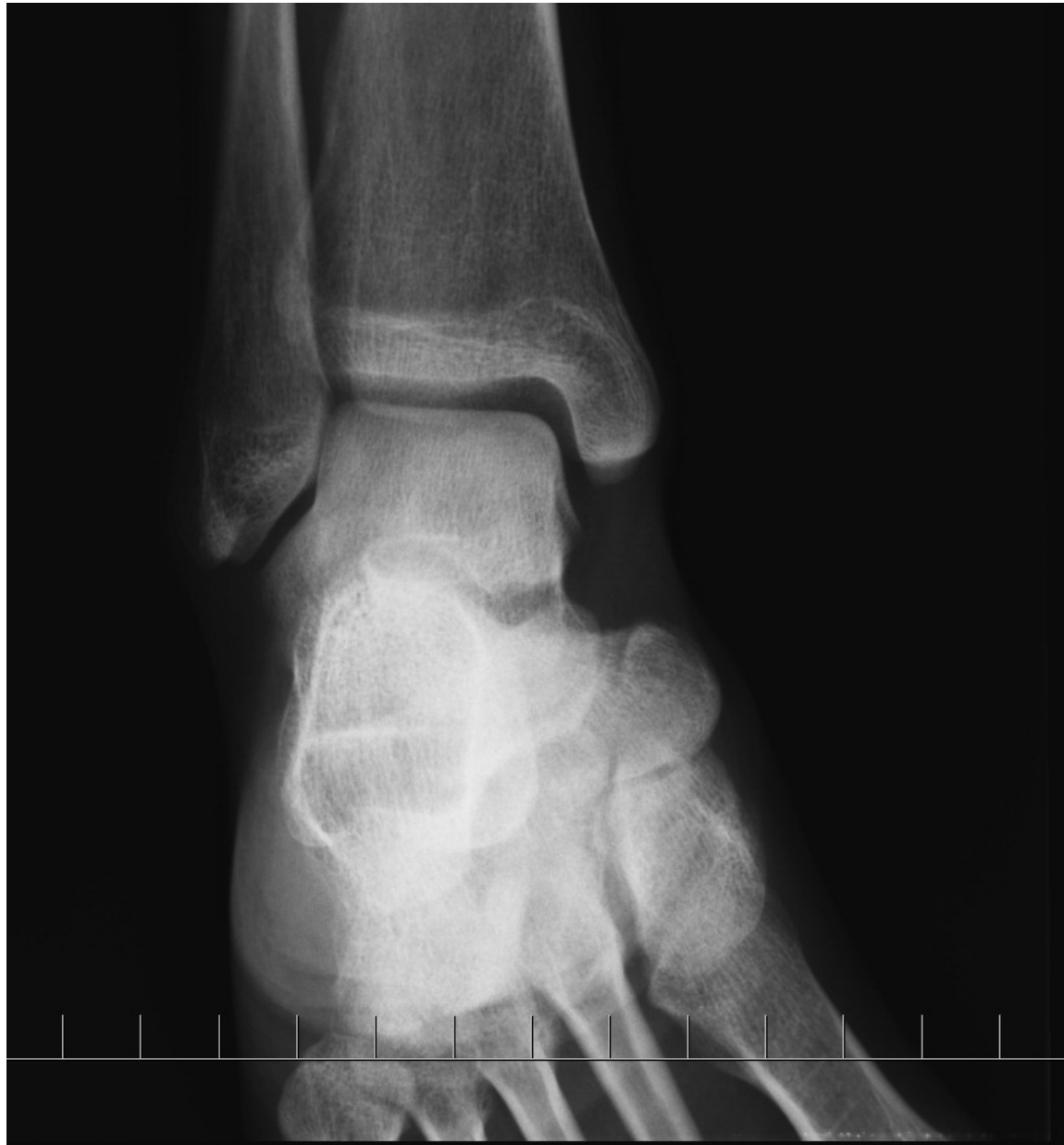

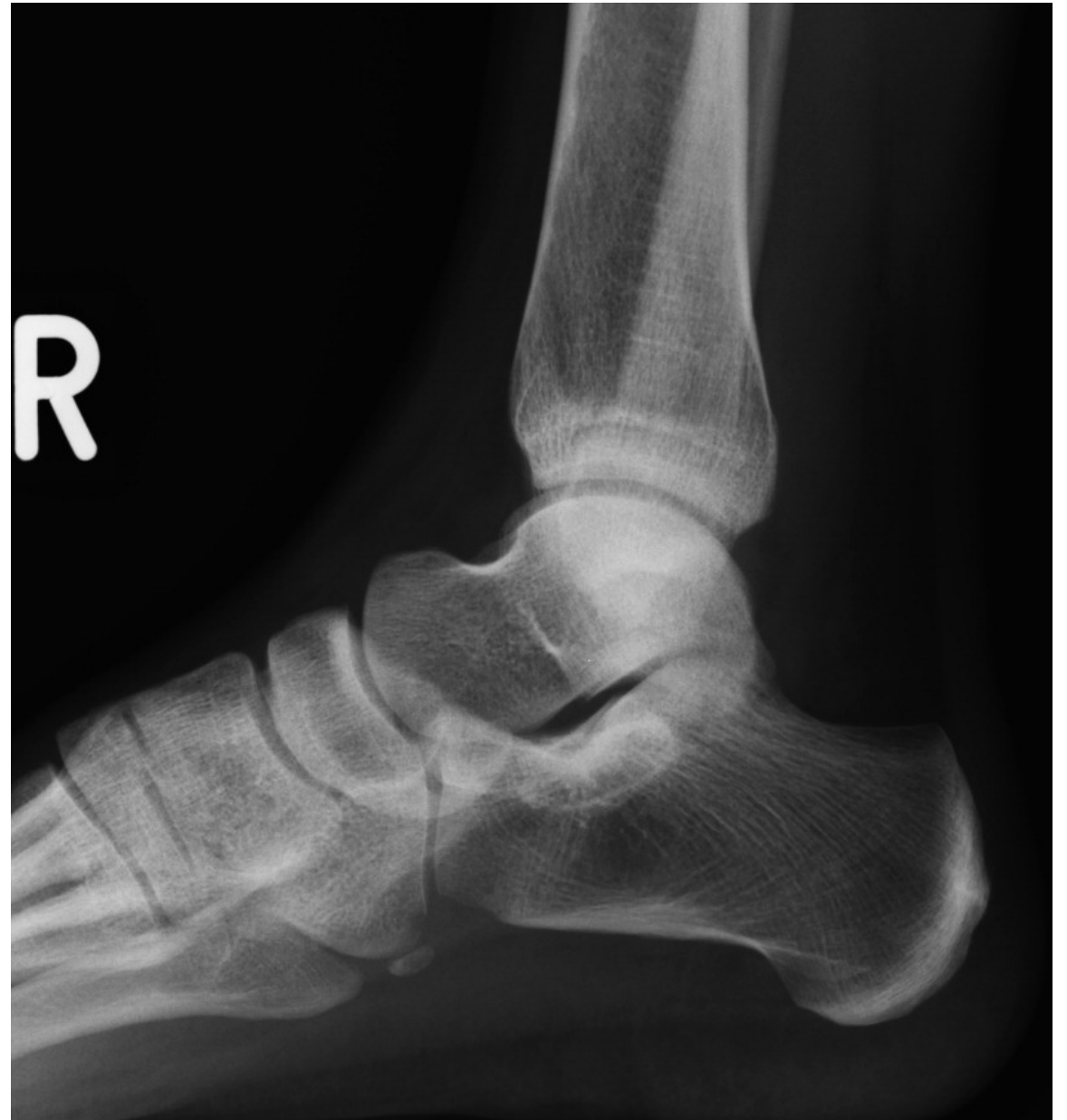

右足関節単純X線写真

T1WI



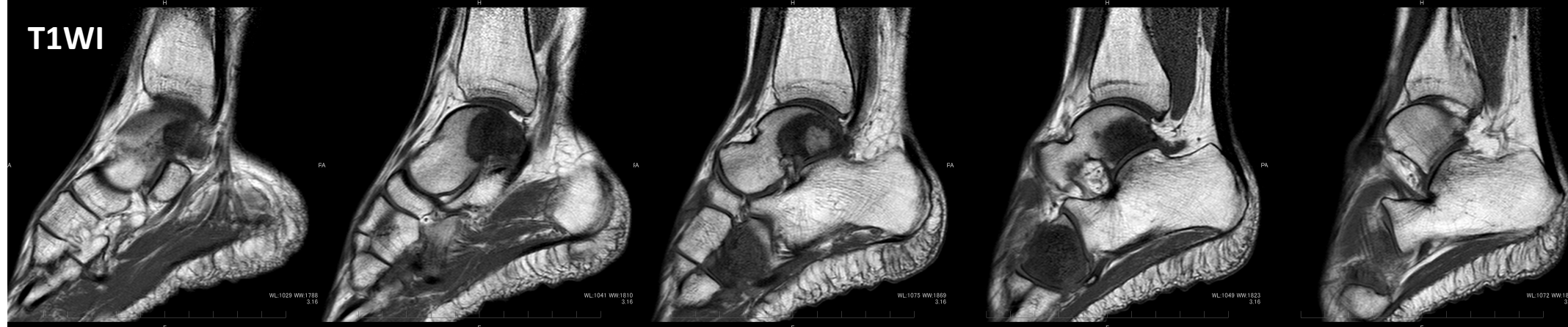

T2WI



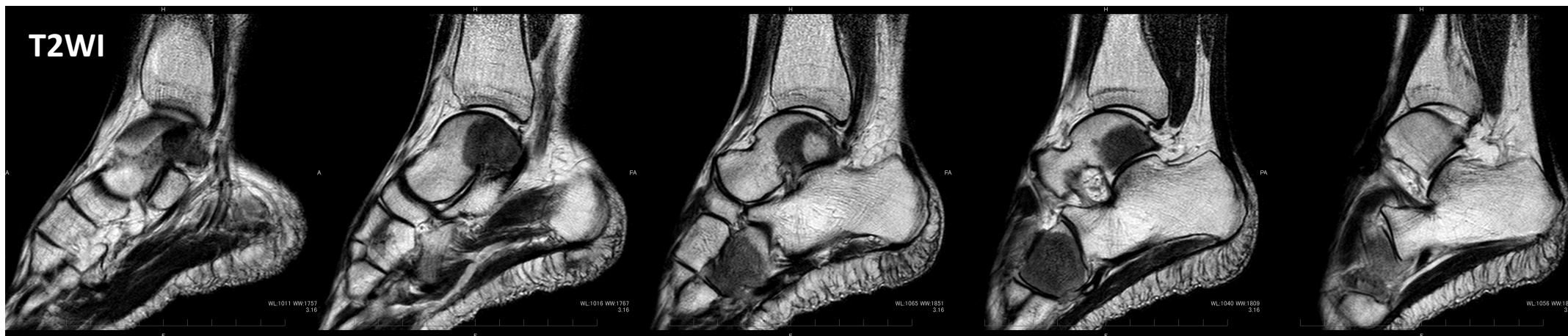

STIR

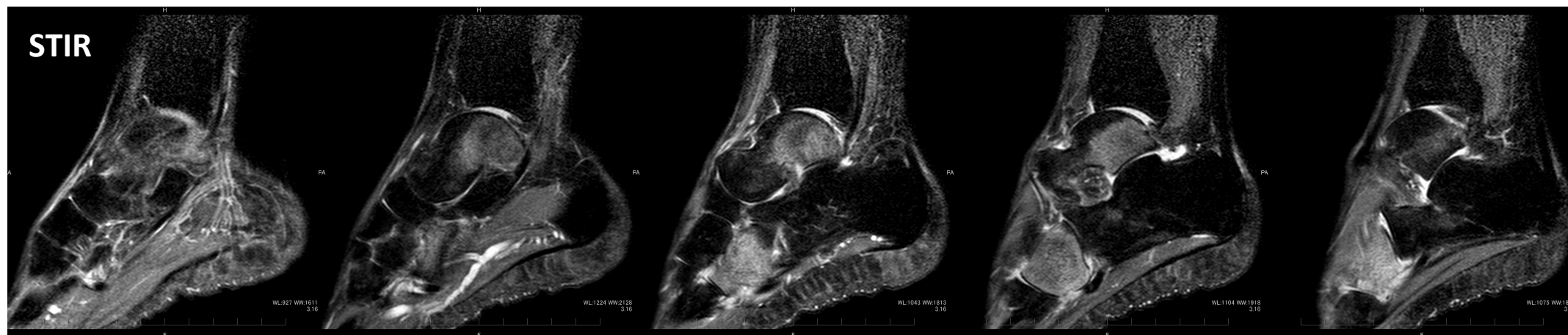

T2WI



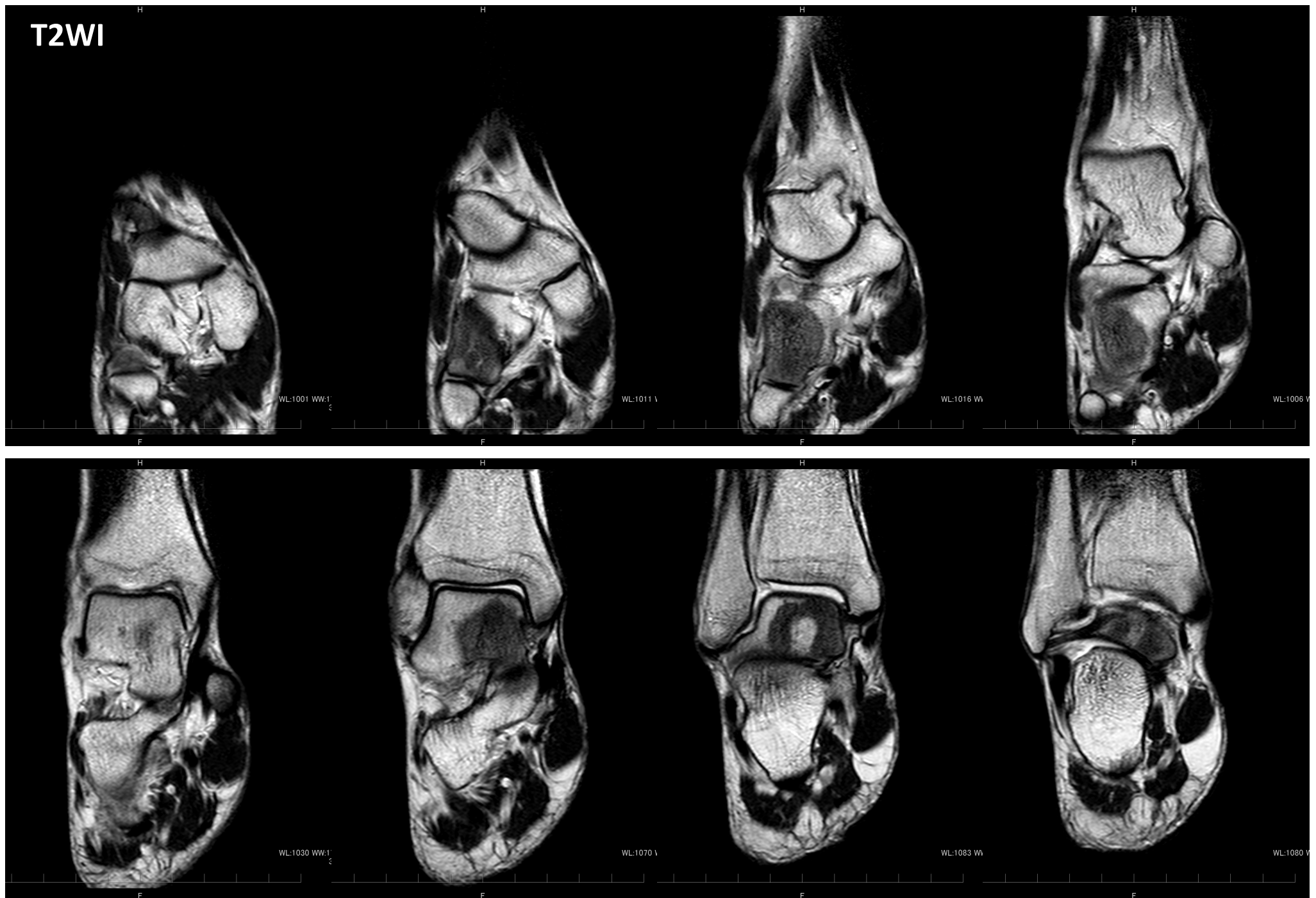

T2WI





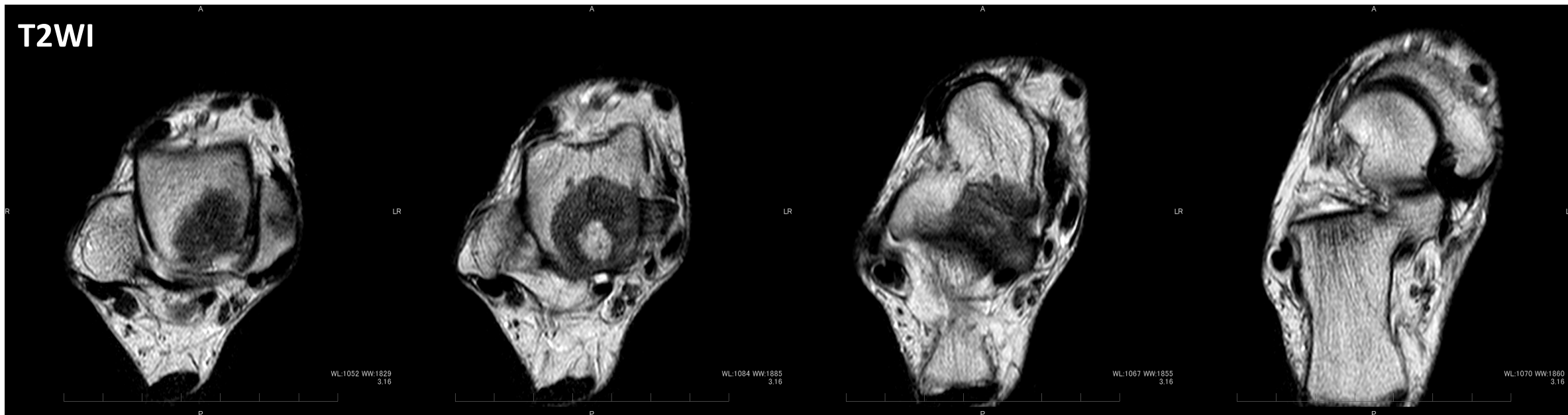

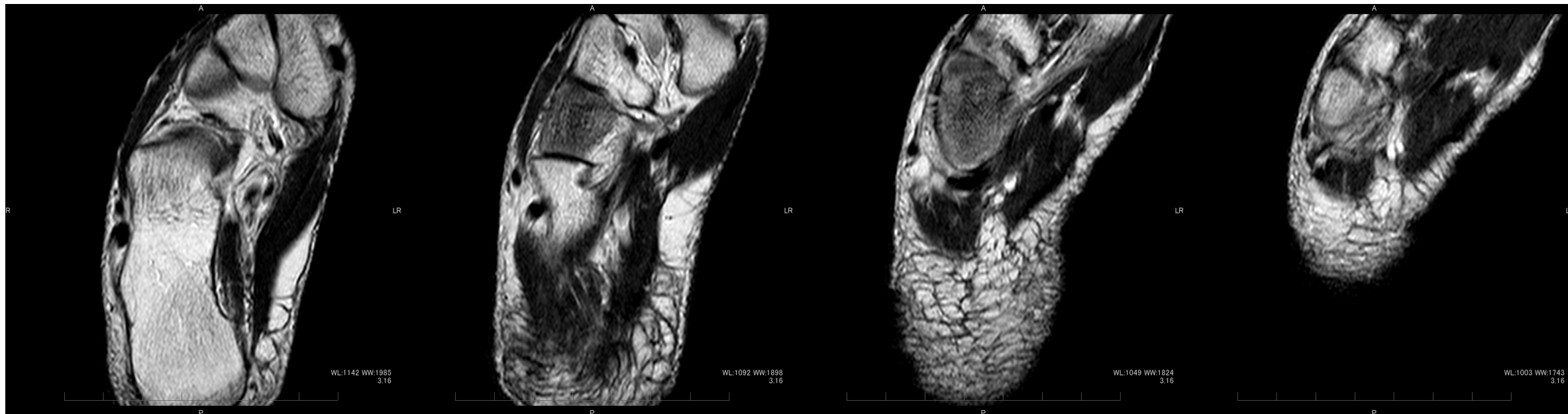

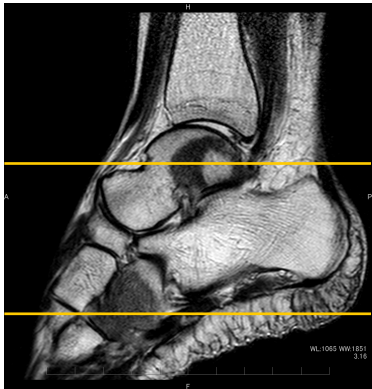

①

②



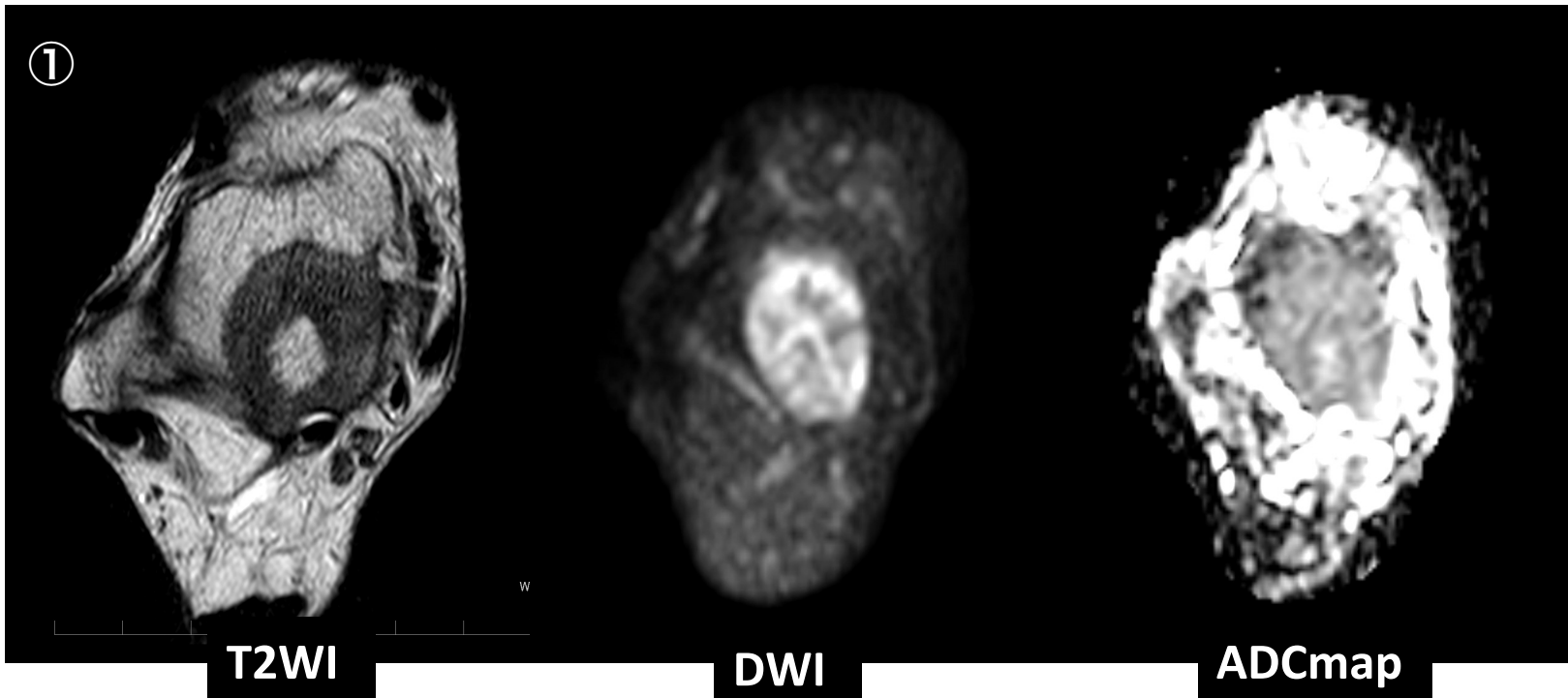

T2WI

DWI

ADCmap

