

**第32回骨軟部放射線研究会
症例検討
症例 6**

30歳台 女性

- 主訴：右大腿内側の腫脹、軽度の疼痛
- 現病歴：2年前より誘因なく右大腿内側の腫脹が出現、経過観察していたが、徐々に腫脹が増悪し圧痛も出現、軟部腫瘍を疑われた
- 身体所見：右大腿内側に径10cm大の腫瘤触知、弾性軟、圧痛なし
- 血液検査：異常なし

単純X線撮影



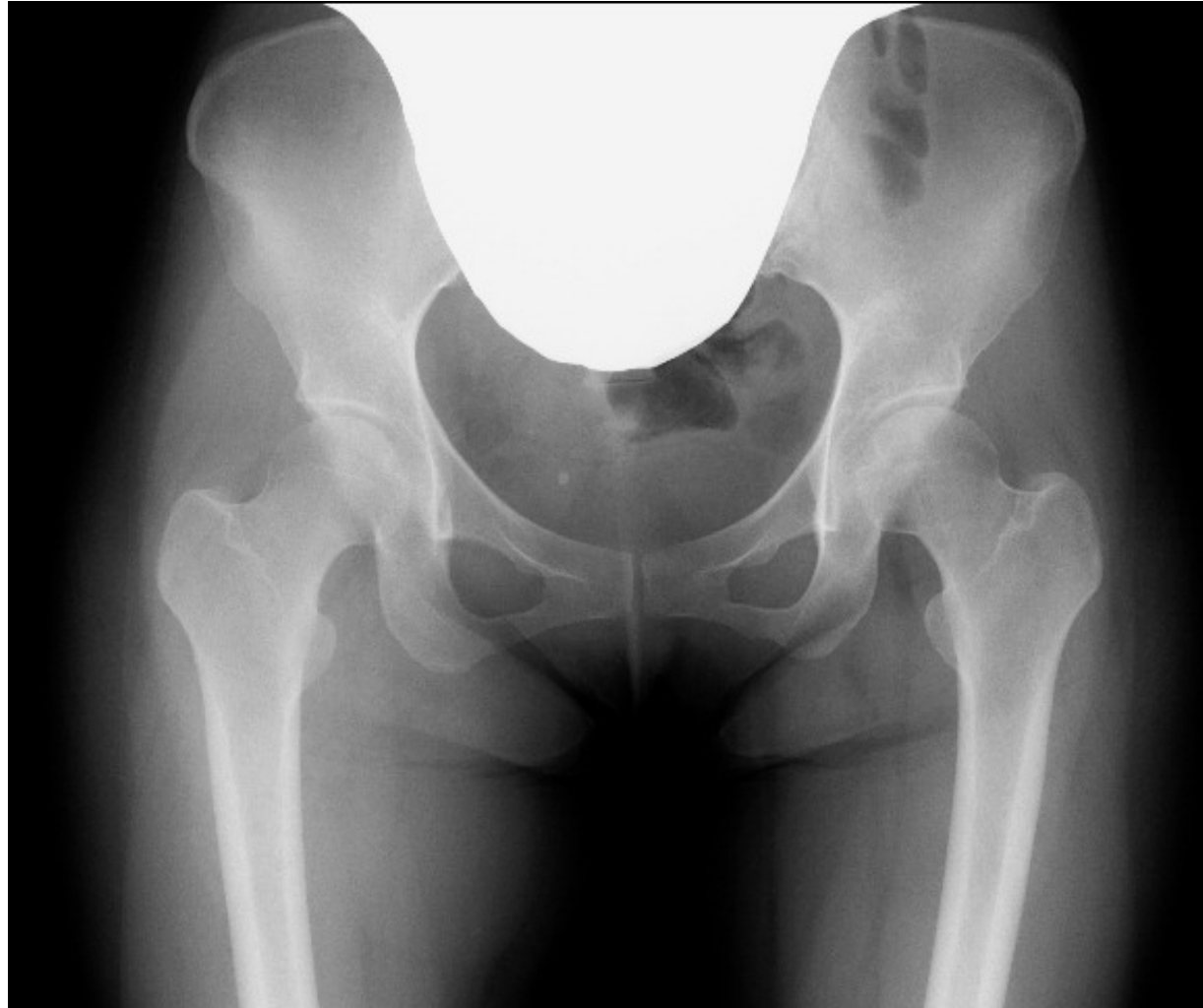

MRI



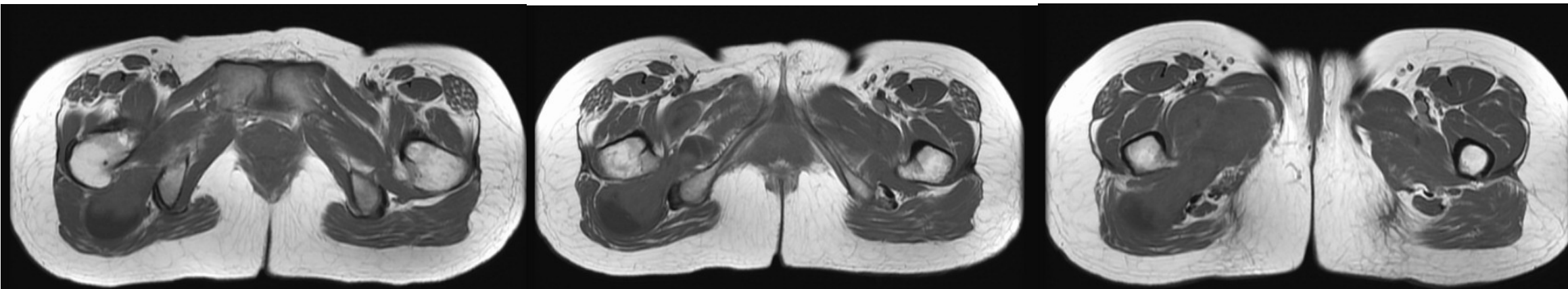

T1WI

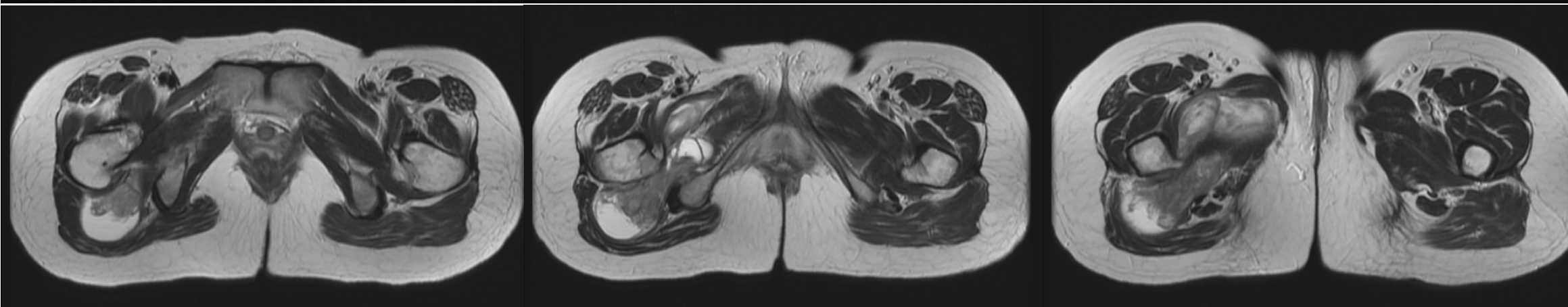

T2WI

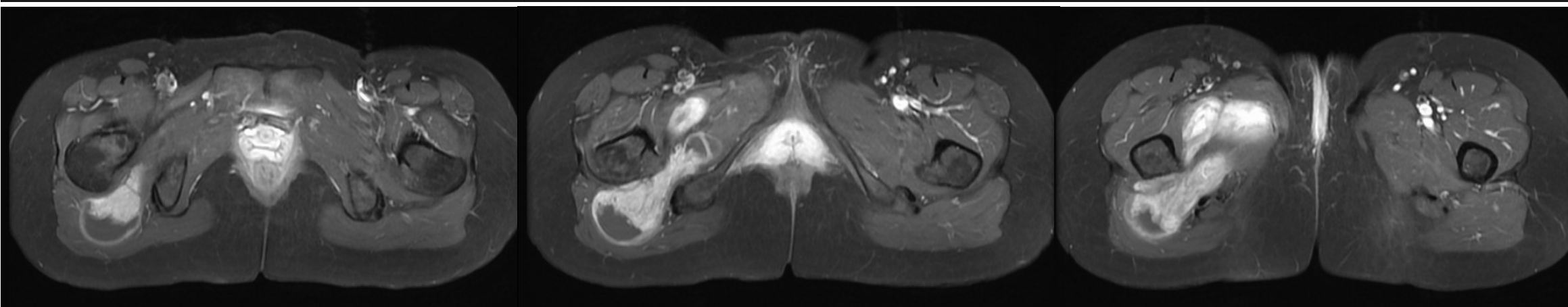

造影

MRI



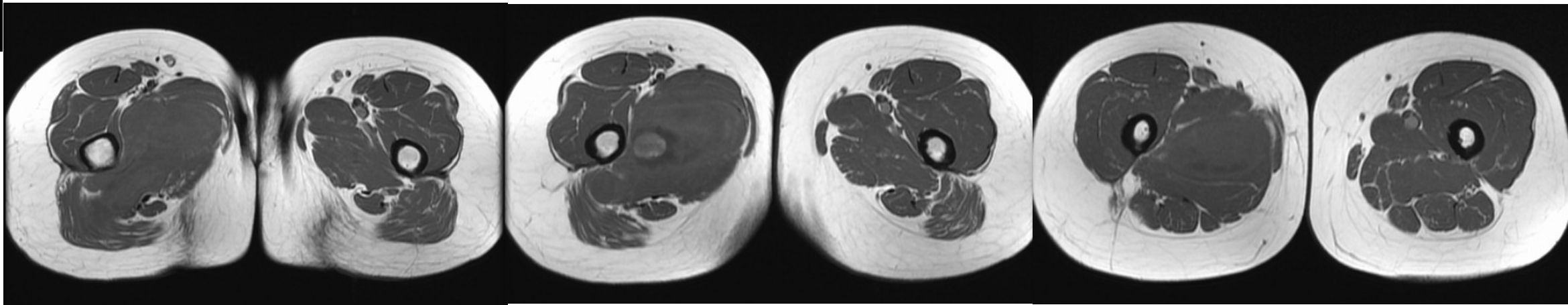

T1WI



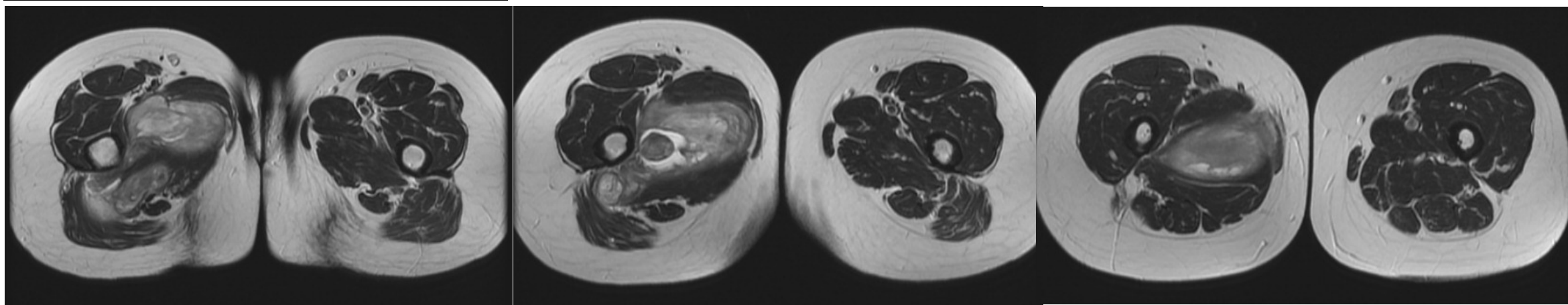

T2WI



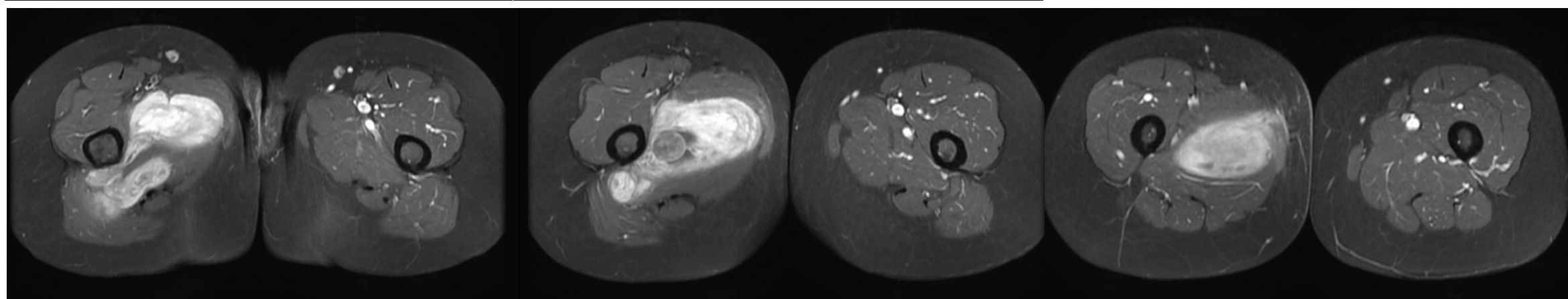

造影

MRI

T1WI



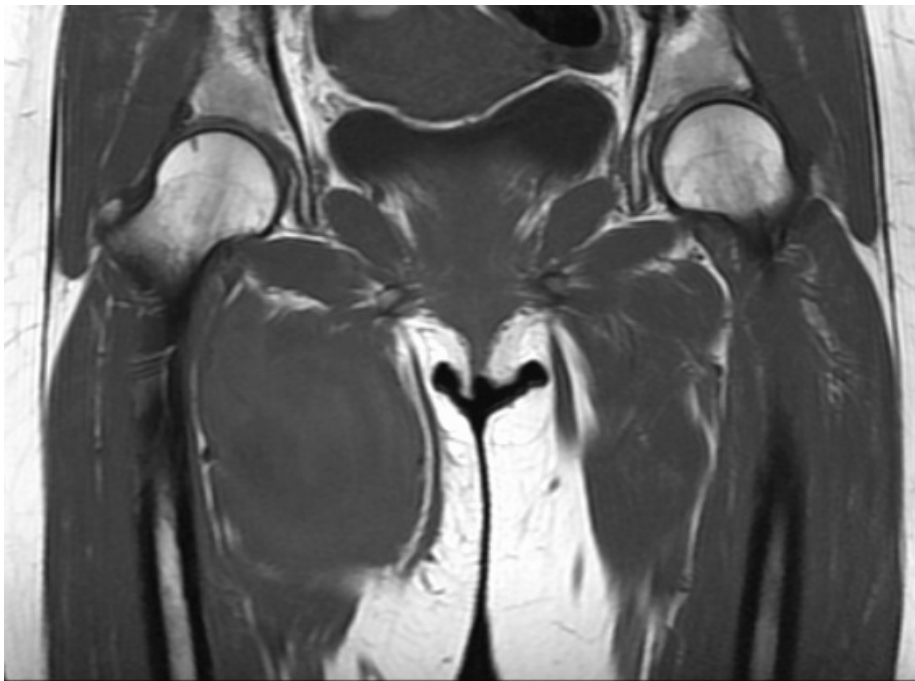

T2WI



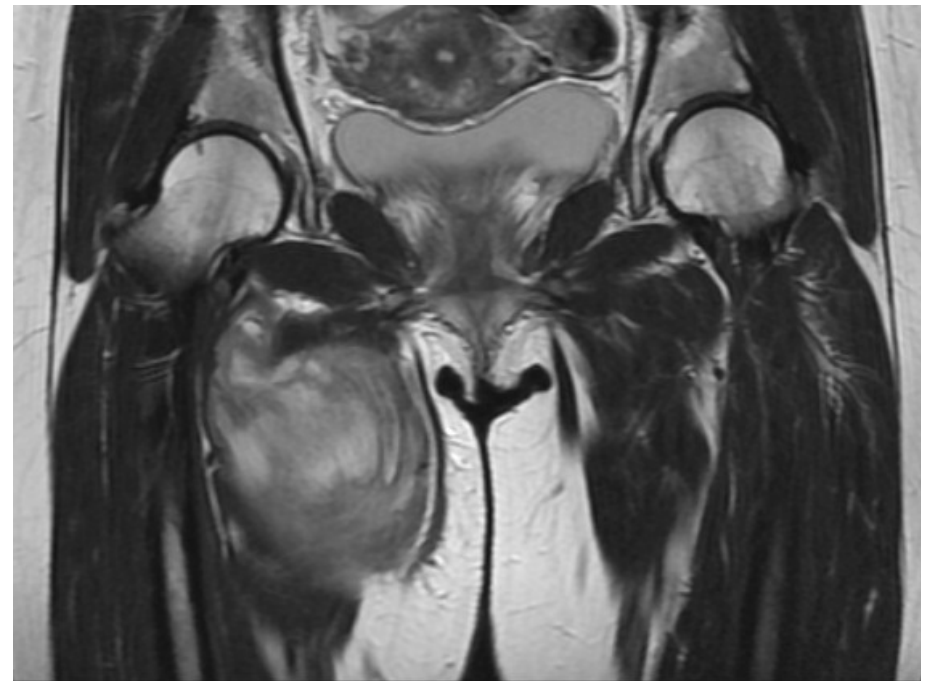

STIR

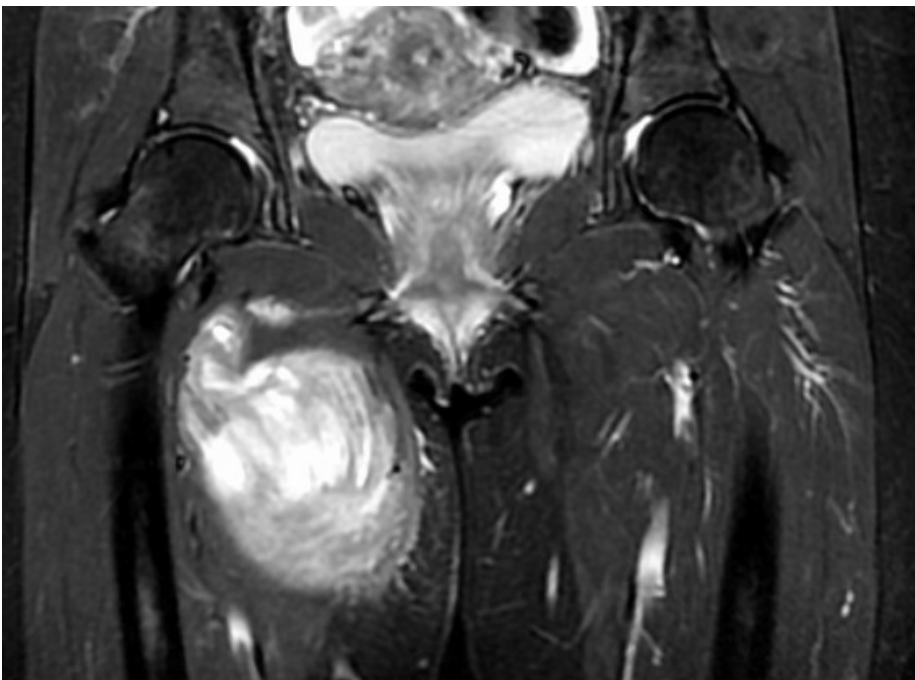

造影

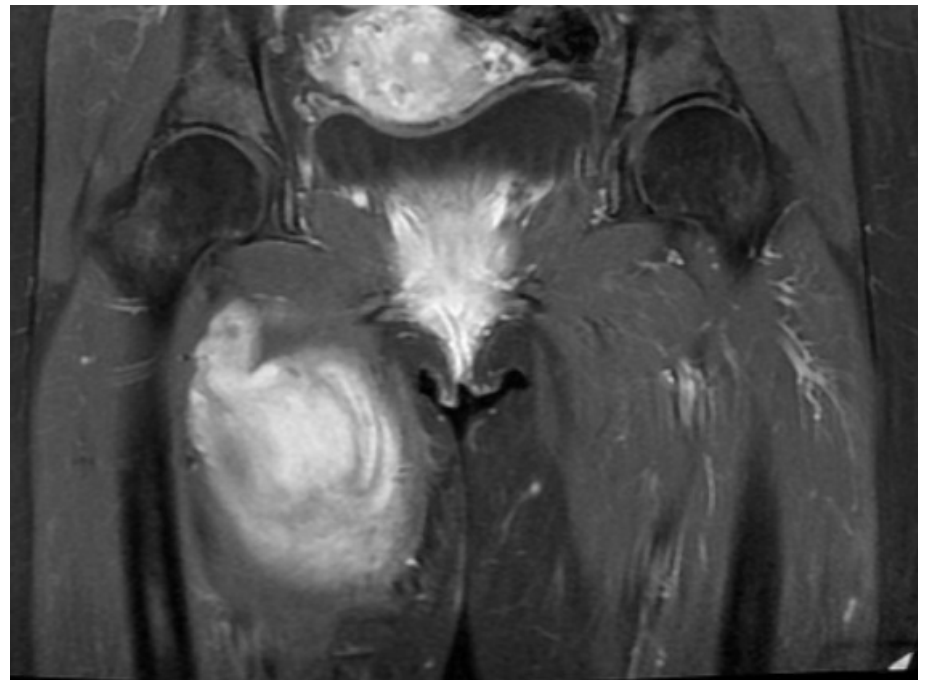

MRI

T1WI



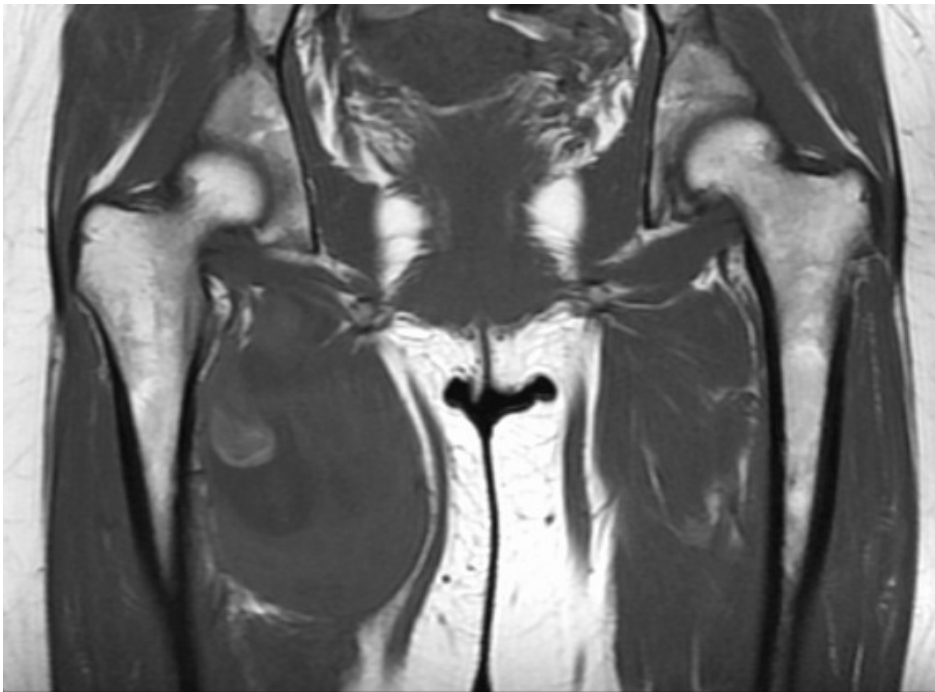

T2WI



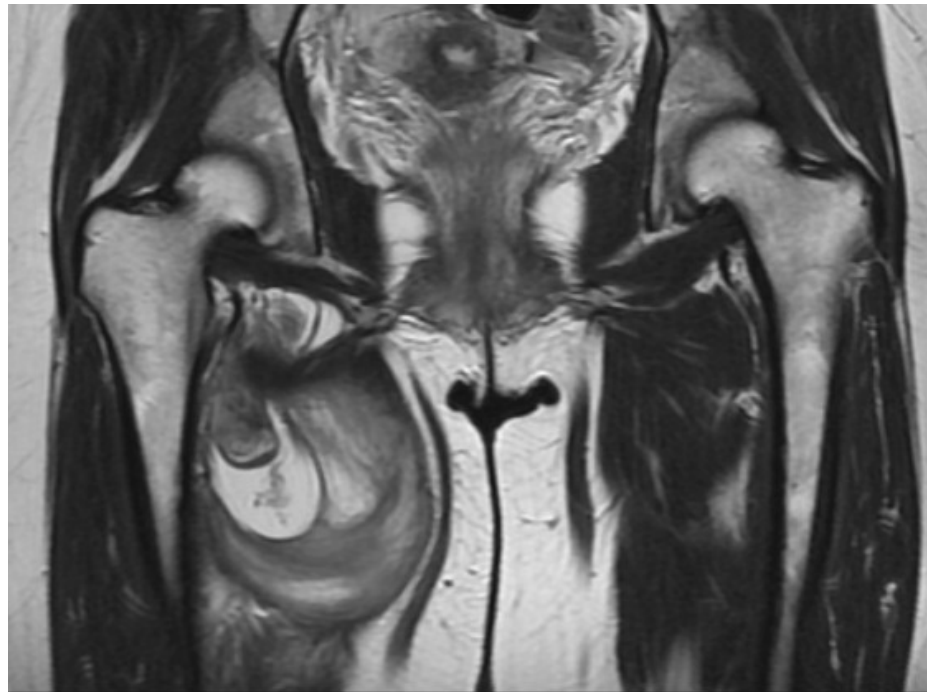

STIR



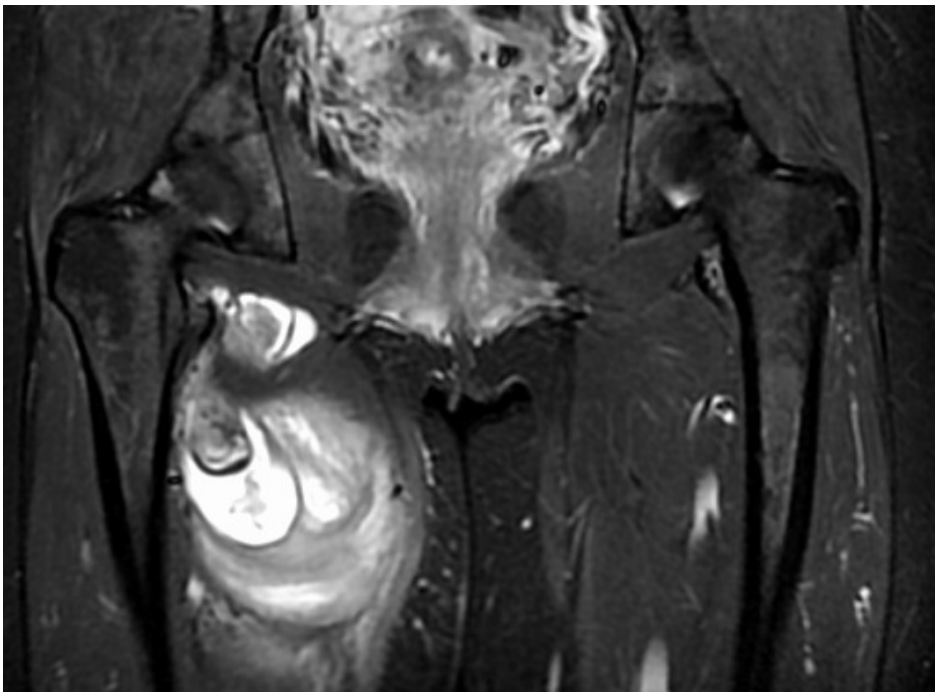

造影



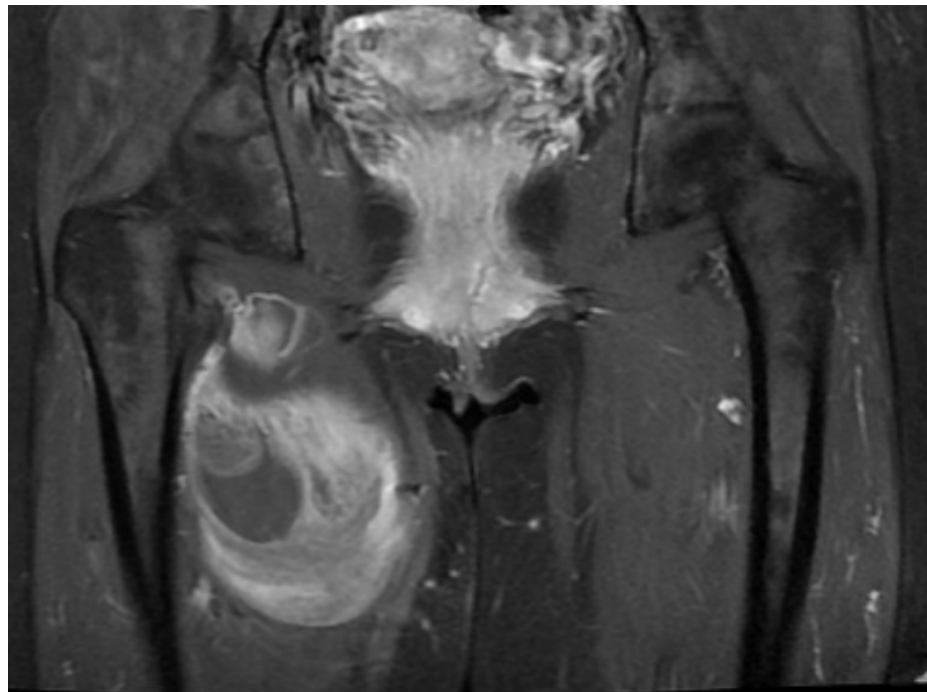

關節造影



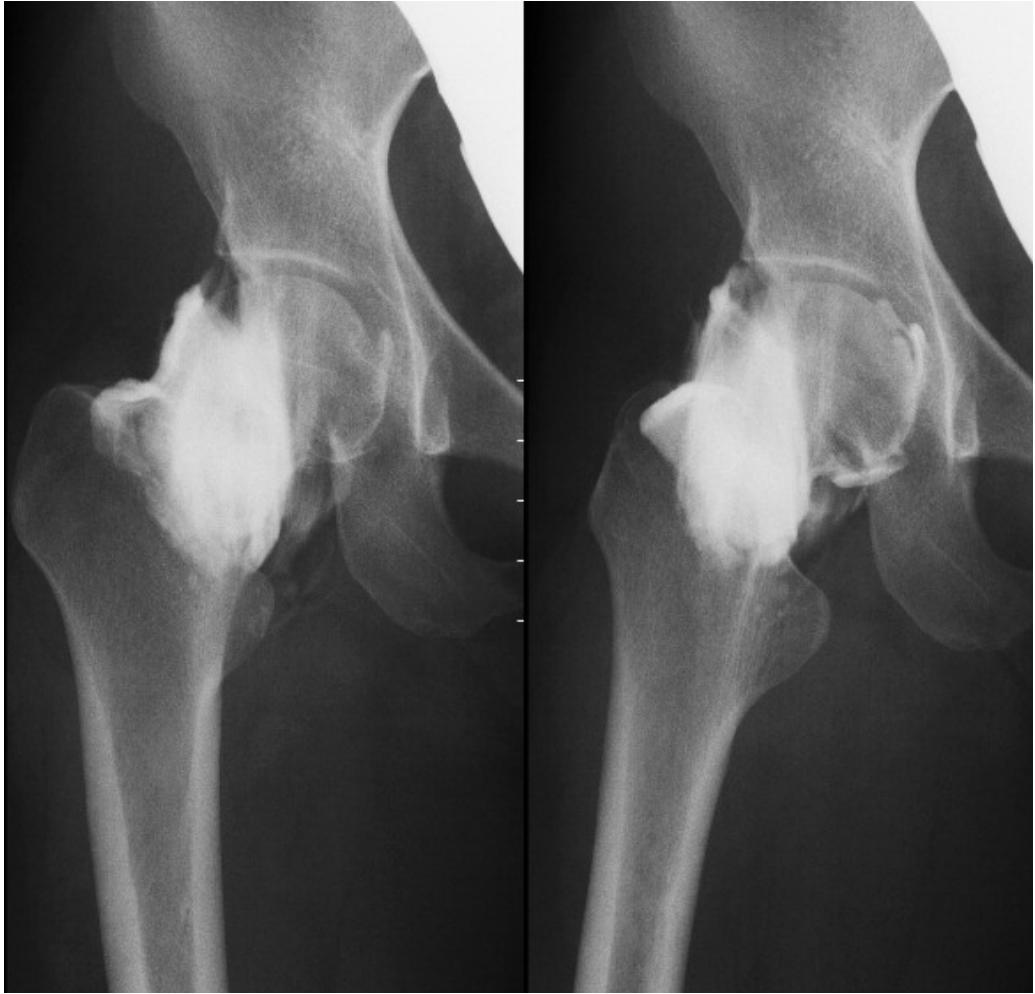

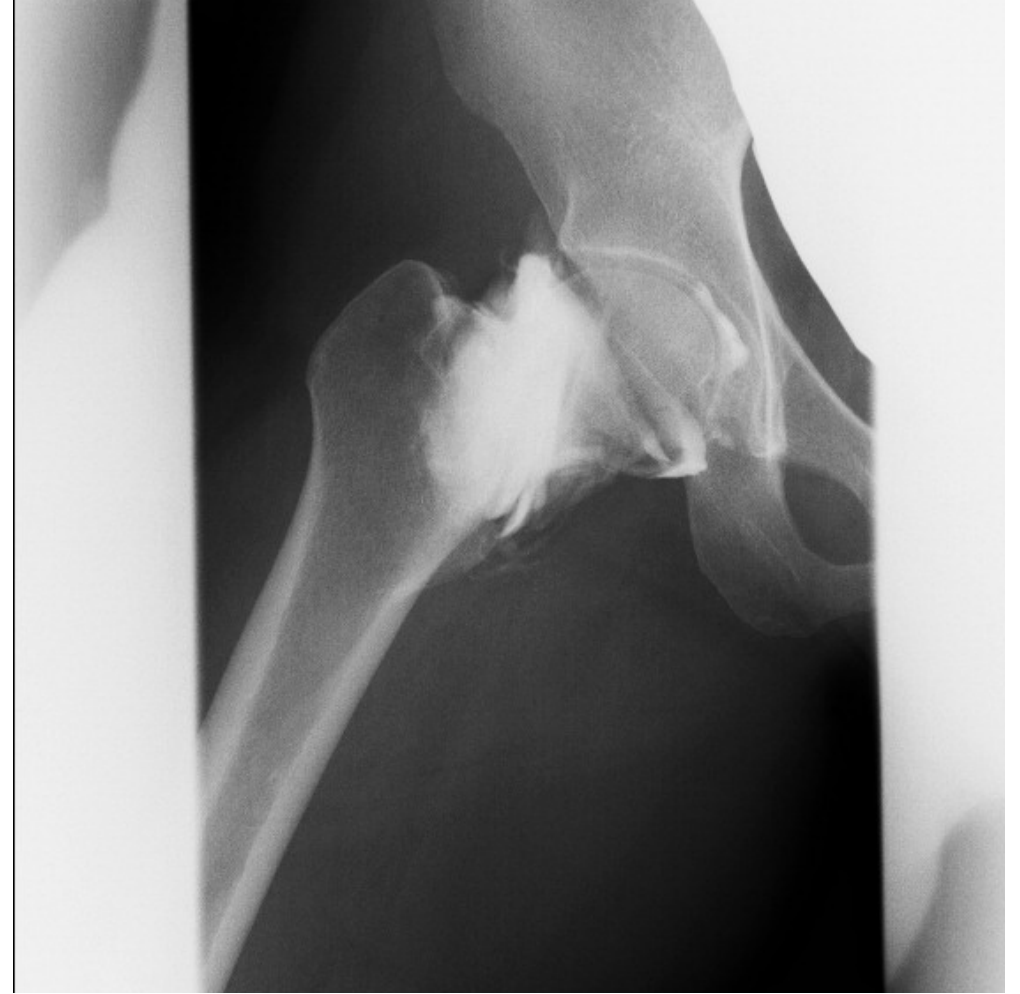

造影CT

